

Case Portfolio

Cases documented by

Dr. Kenneth Van Stralen, Dr. Minas Leventis, Dr. Alexander De Greef, Prof. Wim Teughels, Dr. Mustafa Ozcan, Dr. Cristiano Caleffi, Dr. Bernardo Passoni, Dr. Yasmina Miss, Dr. Stuart Kilner, Dr. Alexandre Rovisco, Dr. Federico Mandelli, Dr. Ira Reiz, Dr. Marcus Engelschalk, Dr. Delia Irani, Dr. Violeta Claus, Dr. Fabio Manuel Filannino, Dr. Alina Lazar, Dr. Fabrizia Luongo, Dr. Andrew Johnson, Dr. Eleonora Solyom, Dr. Cleopatra Nacoupulos, Prof. Roberto Crespi, Dr. Koromantzos, Dr. Yin Hui, Dr. Peter Brabant, Dr. Mohammed El Farouki, Dr. Sofia Karapataki

LAST UPDATED: NOVEMBER 2022

Applications of Elemental® hydroplastic bacteriostatic granulate.

Background: zinc (Zn2+) has anti-inflammatory, antibacterial and wound healing properties.

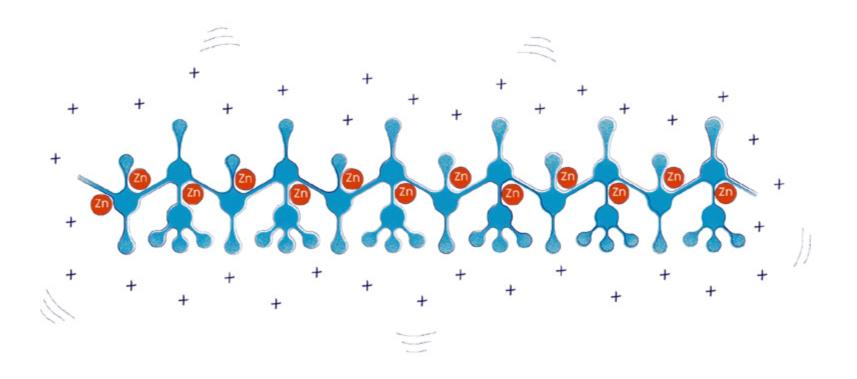

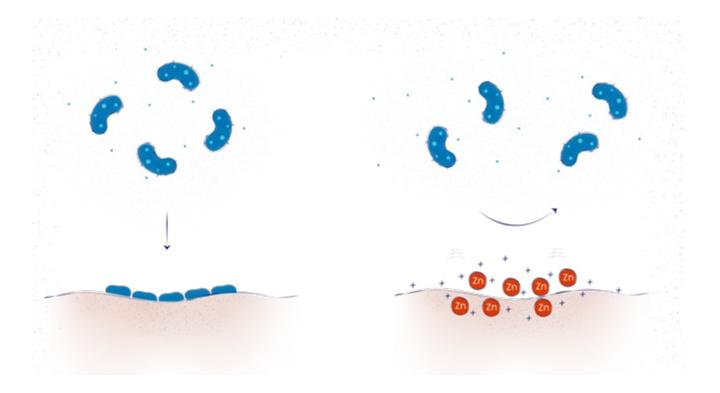

Elemental leverages the antibacterial, anti-inflammatory and wound-healing properties of zinc by incorporating Zn2+ ions in our dental polymers.

The Elemental technology inhibits bacterial & biofilm growth.

Zinc in Wound Healing Modulation: https://www.ncbi.nlm.nih.gov/pmc/articles/PMC5793244/?report=classic Zinc in wound healing: theoretical, experimental, and clinical aspects: https://pubmed.ncbi.nlm.nih.gov/17244314/ A systematic review on antibacterial activity of zinc against Streptococcus mutans: https://www.ncbi.nlm.nih.gov/pmc/articles/PMC6128804/ Zinc in Infection & Inflammation: https://pubmed.ncbi.nlm.nih.gov/28629136/

Determination of antimicrobial activity.

1.00E+06

1.00E+05

1.00E+04

1.00E+03

1.00E+02

1.00E+01

1.00E+00

U0

start of the test

Determination of Antimicrobial Activity against Gram-Negative Bacteria

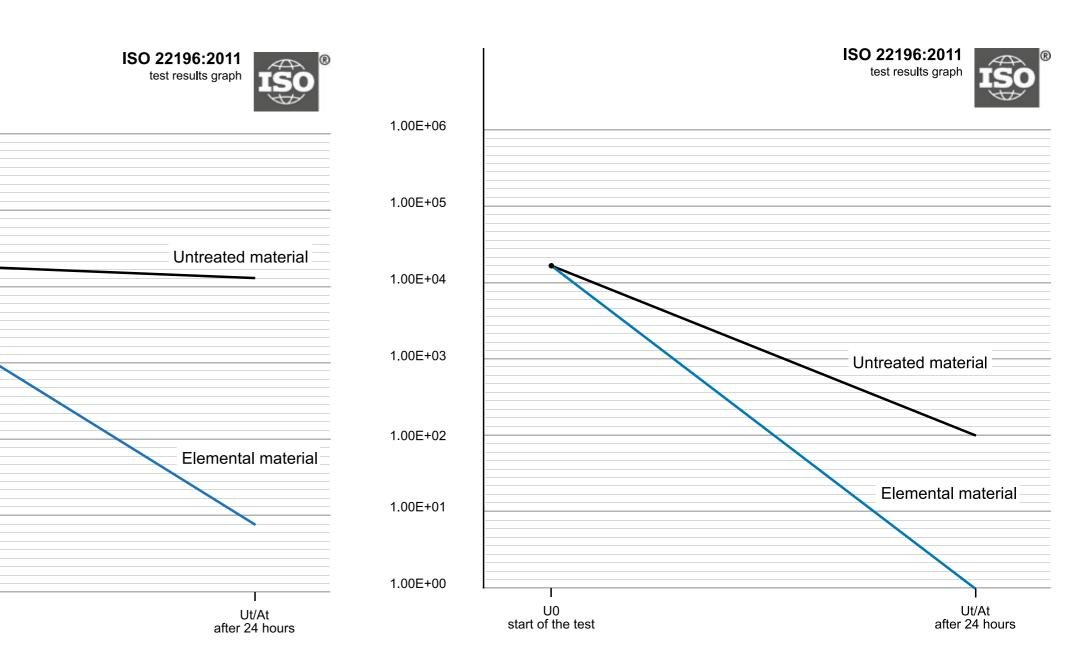

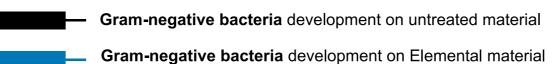

Determination of Antimicrobial Activity

Determination of antibacterial activity (R) = $3,3 \log microbial growth reduction$ Determination of antibacterial activity (R) = >99.9%

selemental[®]

Determination of Antimicrobial Activity against **Gram-Positive Bacteria**

Gram-positive bacteria development on untreated material
 Gram-positive bacteria development on Elemental material

Determination of Antimicrobial Activity

Determination of antibacterial activity (R) = >2,0 log microbial growth reduction Determination of antibacterial activity (R) = >99%

APPLICATION

Socket seal in extraction socket management, alveolar ridge preservation techniques.

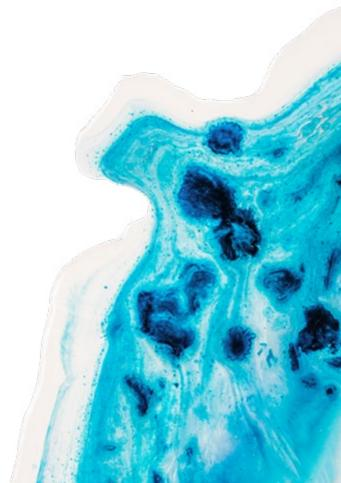



Socket seal Techniques for retention

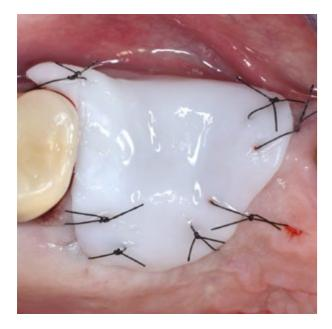

Sutured through the polymer after placement of bone substitute.

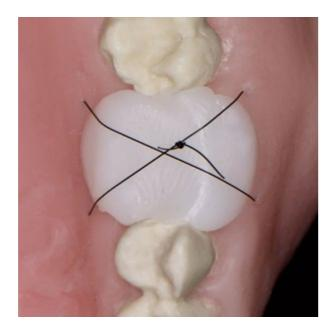

Crisscross sutured over the polymer + mechanical retention under the curvature of the adjacent teeth, after placement of bone substitute.

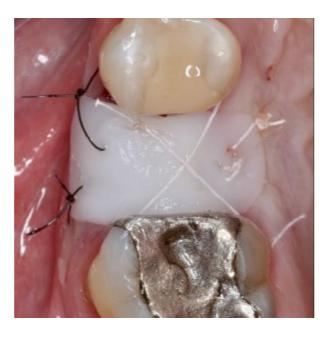

Combination of crisscross, through the polymer and mechanical retention under the curvature of the adjacent teeth, after placement of bone substitute.

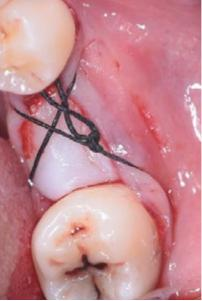

Sutured over the polymer, after placement of PRF.

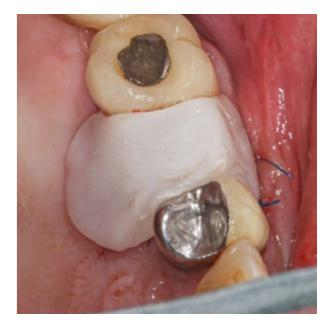

Mechanical retention on the adjacent teeth and tissue after placement of PRF.



Socket seal Healing results

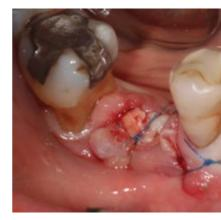

Platelet-Rich Fibrin

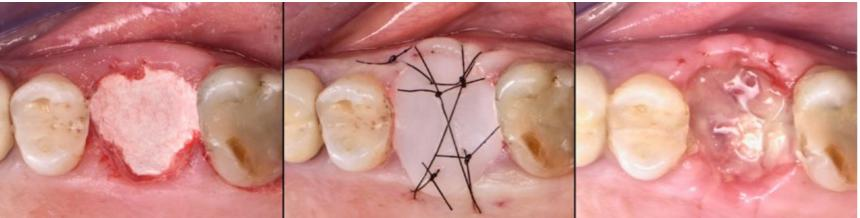

Synthetic bone substitute

Elemental polymer dressing

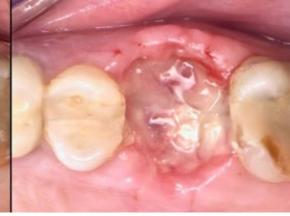

8 days , post-operative

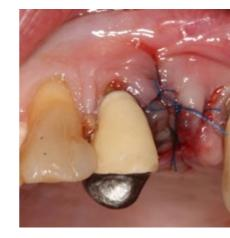

Platelet-Rich Fibrin

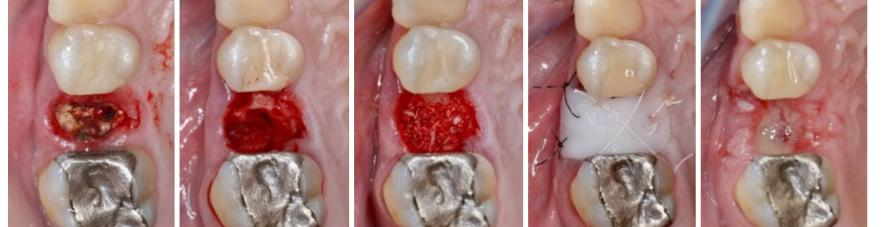

Allogenic cancellous bone

Elemental polymer dressing

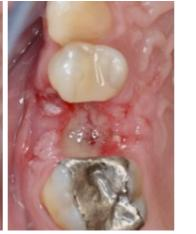

3 days post-operative

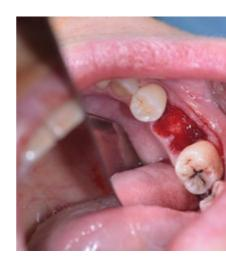

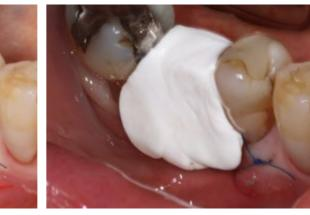

Elemental polymer dressing

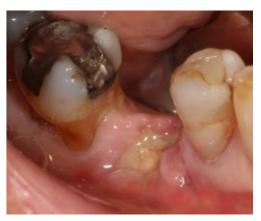

7 days post-operative

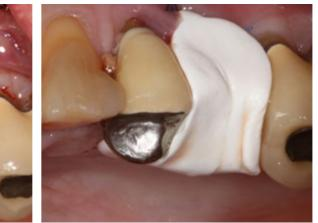

Elemental polymer dressing

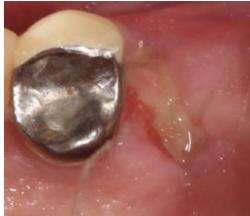

10 days post-operative

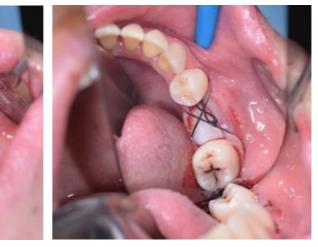

PRF & Elemental polymer dressing

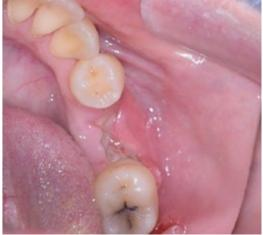

7 days post-operative

Application

Elemental barrier for open healing socket grafting

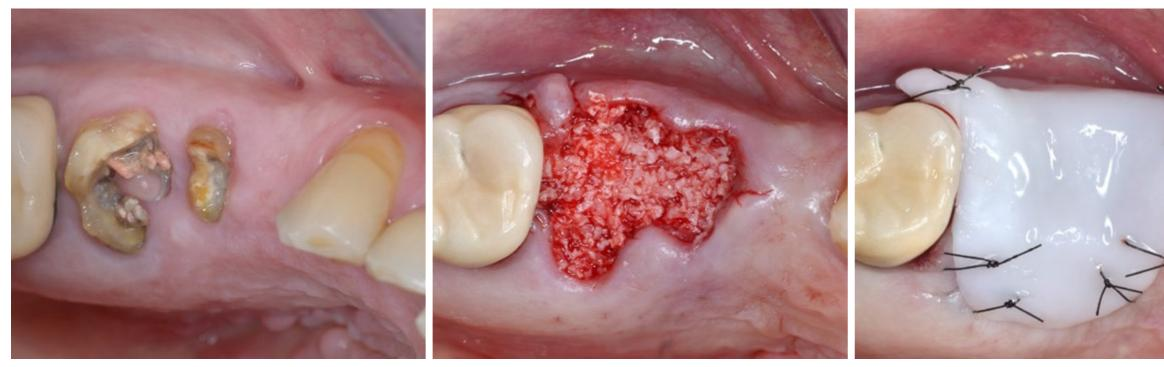

Day of surgery

"No membrane, no sutures over the graft. Just the bone graft, protected by Elemental barrier." "The Elemental polymer stayed in place the first 3 days. My plan was to remove it the 10th post-op day, but the patient had no pain at all so he decided to take scissors and removed by himself at home"

Product used: Elemental Granulate



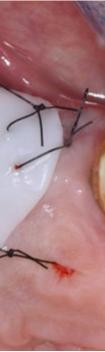

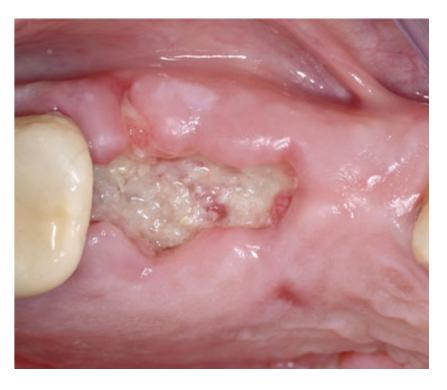

10 day follow-up

"10 days after the extraction and the socket grafting with cancellous allograft. All the graft is in place, fully covered, and embedded in newly-formed connective tissue. Already there is new epithelium proliferating from the periphery. No inflammation, no infection, no pain, no swelling."

br. Minas Leventis

Application

"Using Elemental Oral Surgical Granulate as a Novel Socket Barrier Concept" - Clinical report by Dr. Minas Leventis

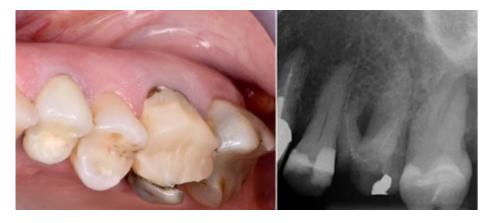

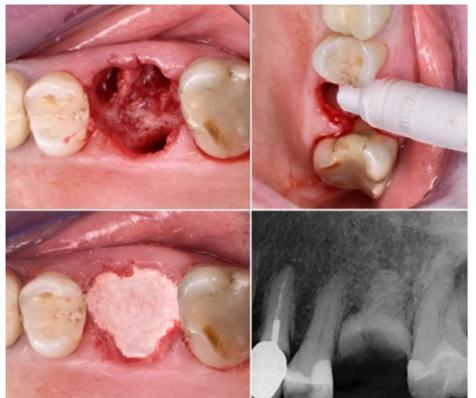

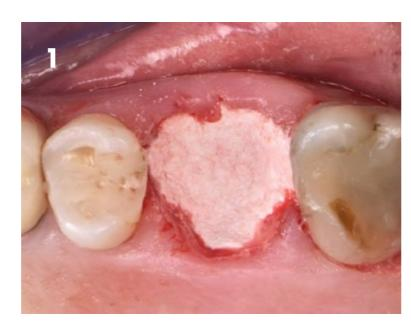

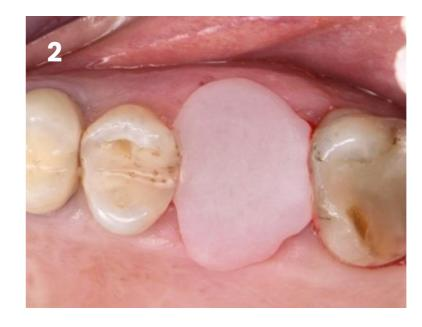

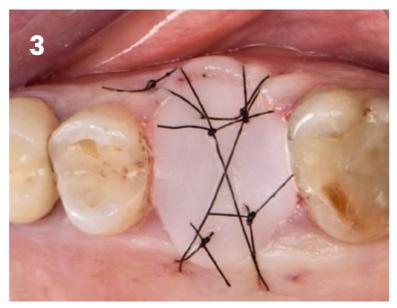

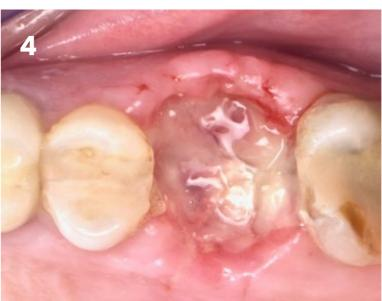



The Elemental polymer dressing was placed over the grafted extraction site, and by applying gentle tactile pressure, it formed a barrier over the grafted socket (fig. 2), covering completely the underlying graft, and extending approximately three millimeters over the surrounding soft tissues. In a few seconds, polymer dressing had hardened in situ and a small number of sutures (SKD monofilament 5-0) were placed to stabilize it further (fig. 3).

Eight days post-op, the Elemental polymer barrier was removed (fig. 4), revealing excellent healing of the area, with no signs of infection, tissue collapse or loss of the graft. The grafted socket was already covered completely by newly-formed uninflamed connective tissue, which proliferated rapidly over the protected bone substitute.



Read full clinical report

Application

Using Elemental Oral Surgical Granulate as a Novel Socket Barrier Concept

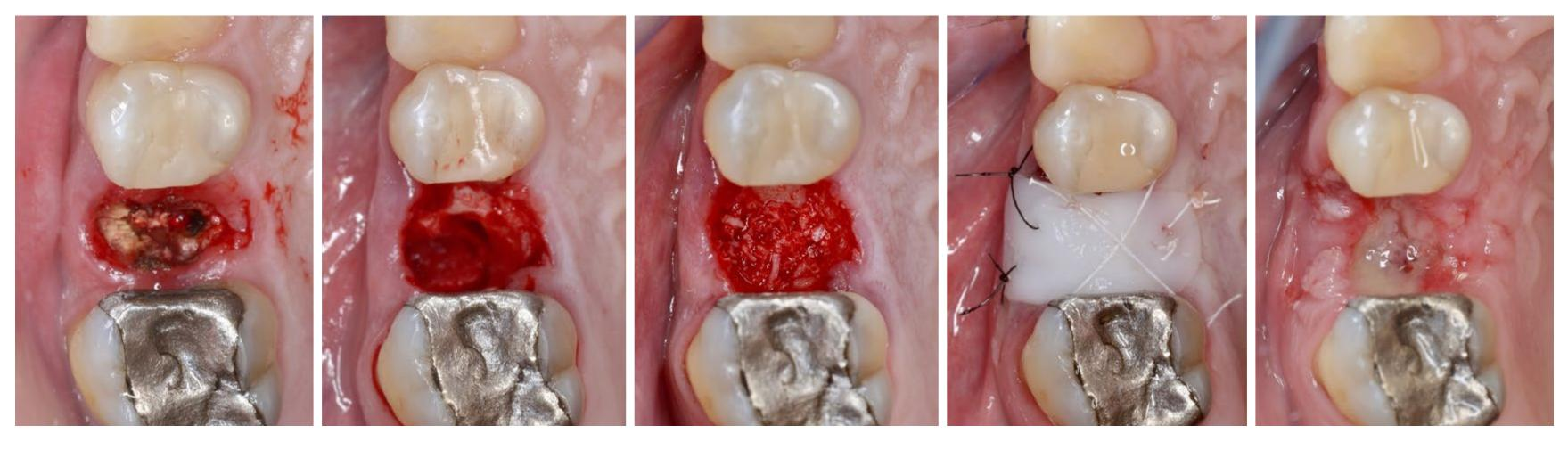

Allogenic cancellous bone

"Here is a socket graft case where I left the Elemental polymer dressing only for 3 days post-op. Not an easy extraction, there was a small bone dehiscence buccally. I used only allogenic cancellous bone for grafting, no membranes. The major benefit is that in just 3 days the site is covered by connective tissue and we secure the graft in place. I don't think that there is any need to keep the polymer any longer."

Product used: Elemental Granulate



Elemental polymer dressing

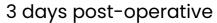

br. Minas Leventis

Application

Using Elemental Oral Surgical Granulate as a Novel Socket Barrier Concept

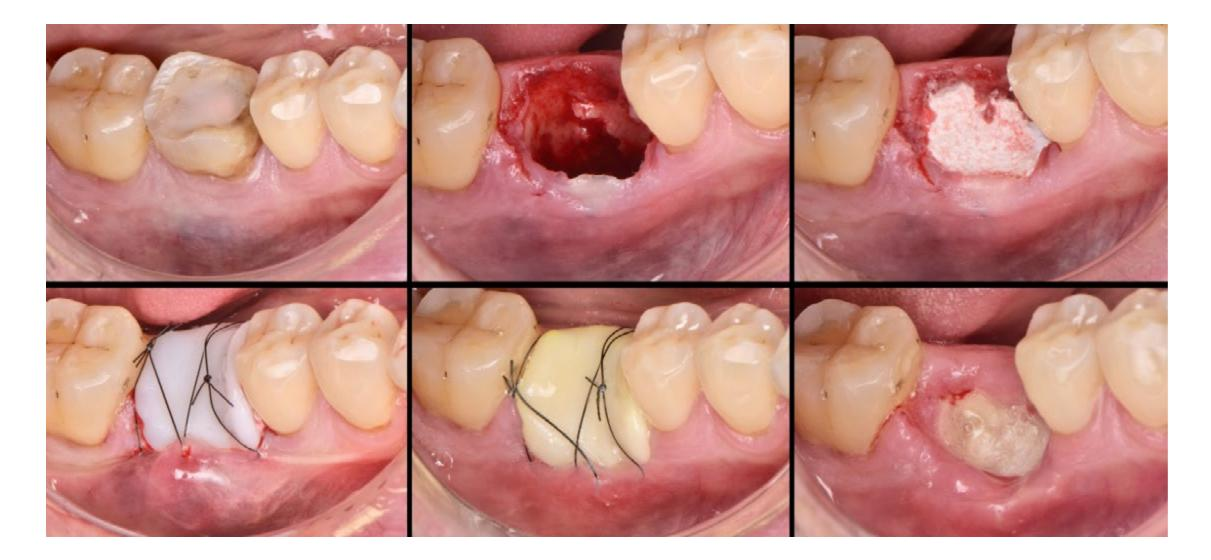

Product used: Elemental Granulate



"Here I left the Elemental 6 days. Very difficult extraction as the roots were ankylosed, I managed to remove it without raising a flap, no septal bone and defective buccal plate.

Grafted with 0.5 cc synthetic silicate b-TCP, no collagen on top, no membrane, no flap to cover it. I stabilised the elemental with two criss cross 5-0 sutures and removed it after 6 days. Even without the stitches it was nicely stable and blocked between the adjacent teeth. The patient had no pain, no swelling, no discomfort, just the area was slightly tender the first days. Excellent result considering it was not an easy extraction.

In my opinion the outcome in this case and clinical scenario is excellent and the polymer fulfilled it's role perfectly: It protected the graft and improved the open healing of the site. So there was no graft loss, which is the main issue, and in 6 days we can observe clinically that the graft is embedded into a rich fibrin network and which is already getting covered by healthy granulation tissue and new epithelium, migrating from the margins of the socket. I believe that the graft is now safe and stable, and the area will heal perfectly by secondary intention, without the need for the polymer anymore.

In conclusion, I believe that the Elemental played a crucial role during the first days of healing of the grafted socket, and this first stage of healing is the most important."

br. Kenneth Van Stralen

Application

Coverage of the extraction socket after explant and placement of PRF

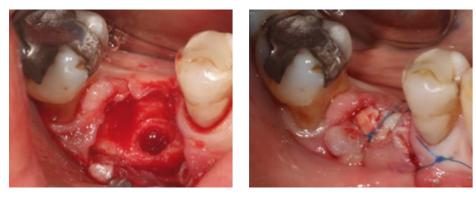

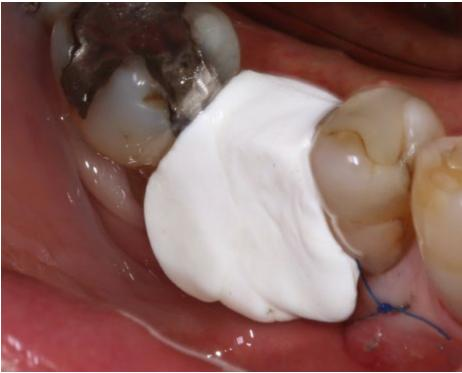

Day of surgery

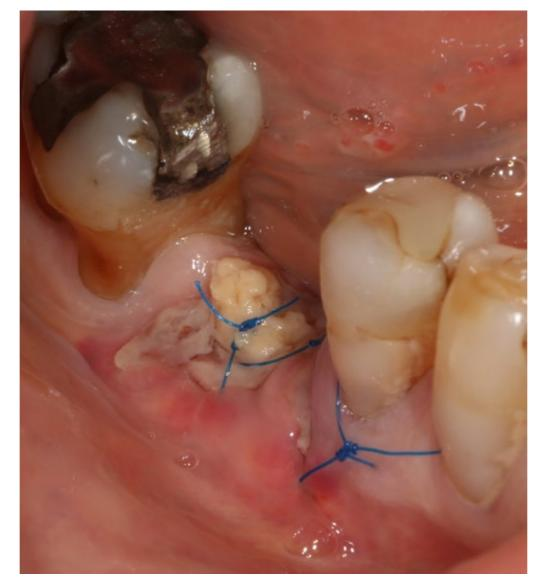

4 days post-operative

Product used: Elemental Granulate



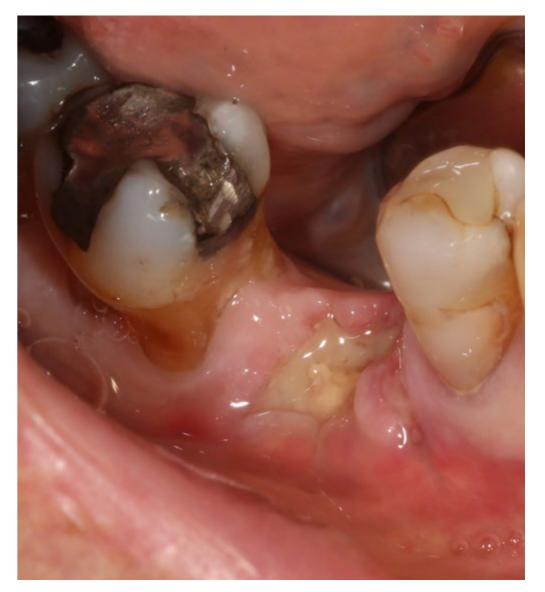

10 days post-operative

Application

Sealing of the extraction socket after PRF placement

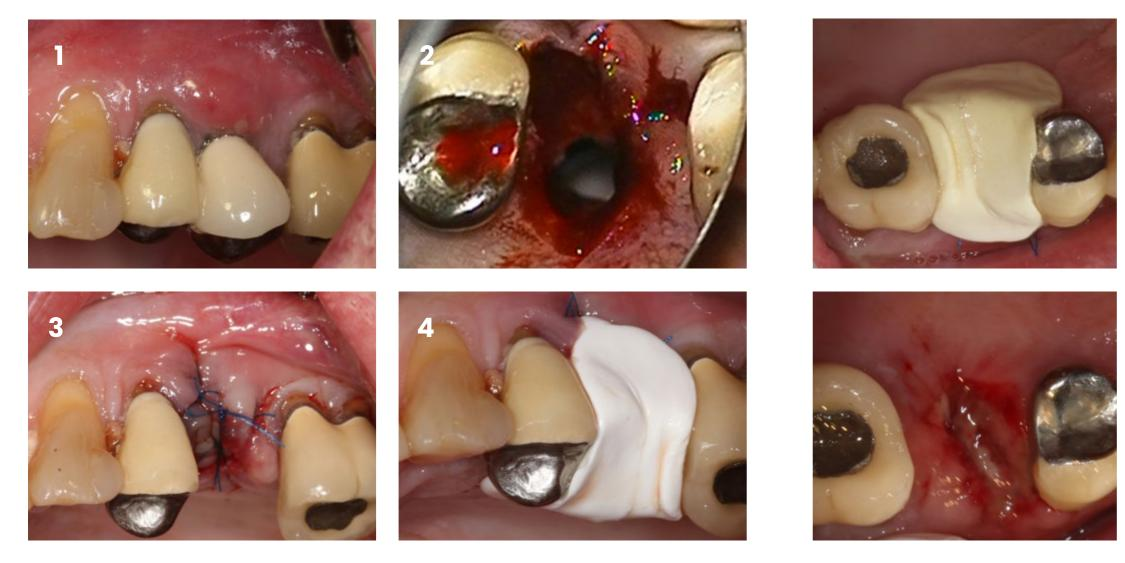

7 days post-operative Removal of Elemental

Day of surgery Fig 1: pre-operative, Fig 2: perforation, Fig. 3: placement of PRF, Fig. 4:. coverage with Elemental

Product used: Elemental Granulate



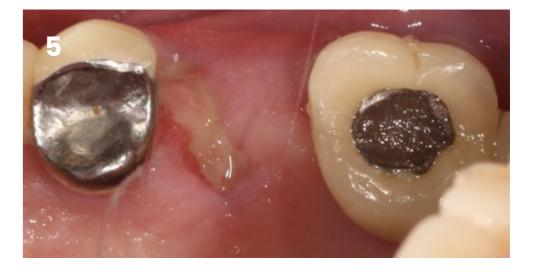

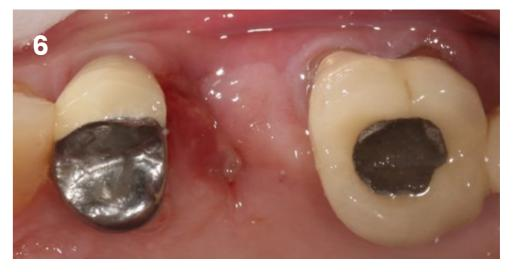

10 days, 16 days post-operative

10 days post-op (fig. 5), 16 days post-op (fig. 6)

Application

Sealing of the extraction socket after PRF placement

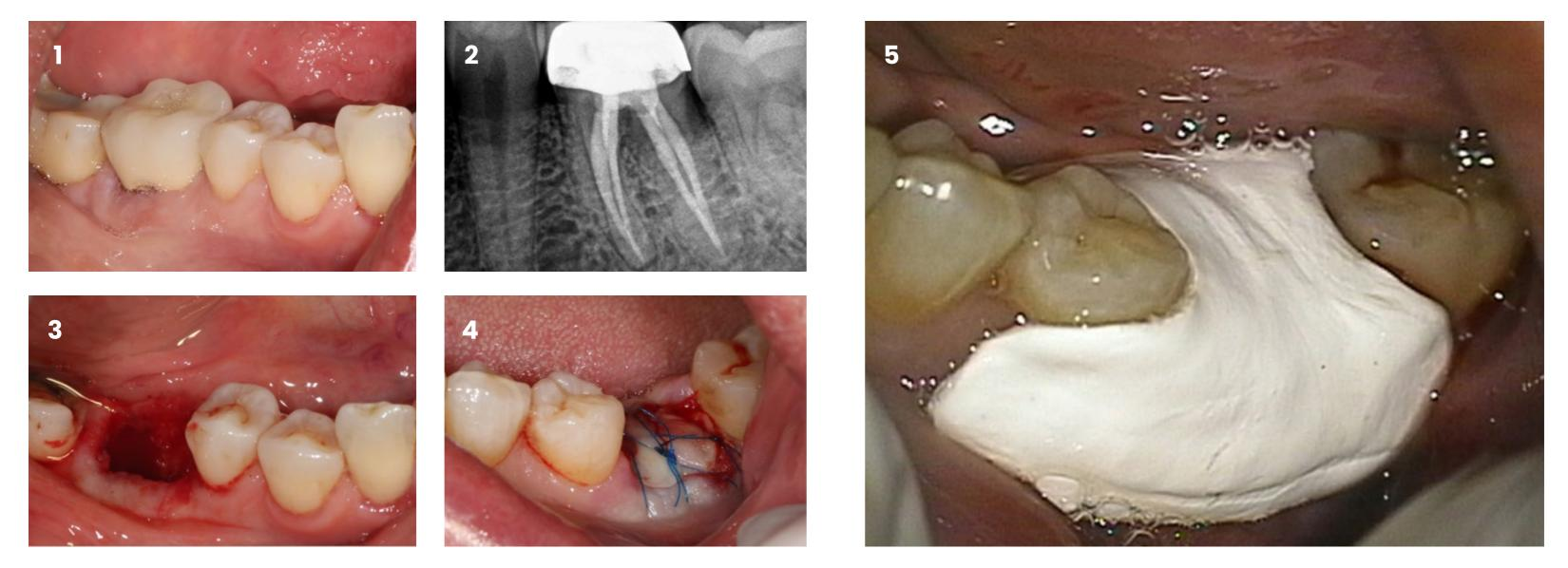

Day of surgery

Fig. 1: pre-operative view, Fig. 2: x-ray, Fig. 3: extraction, Fig. 4: PRF placed and sutured, Fig. 5: Elemental barrier placed.



Application Sealing of the extraction socket after PRF placement

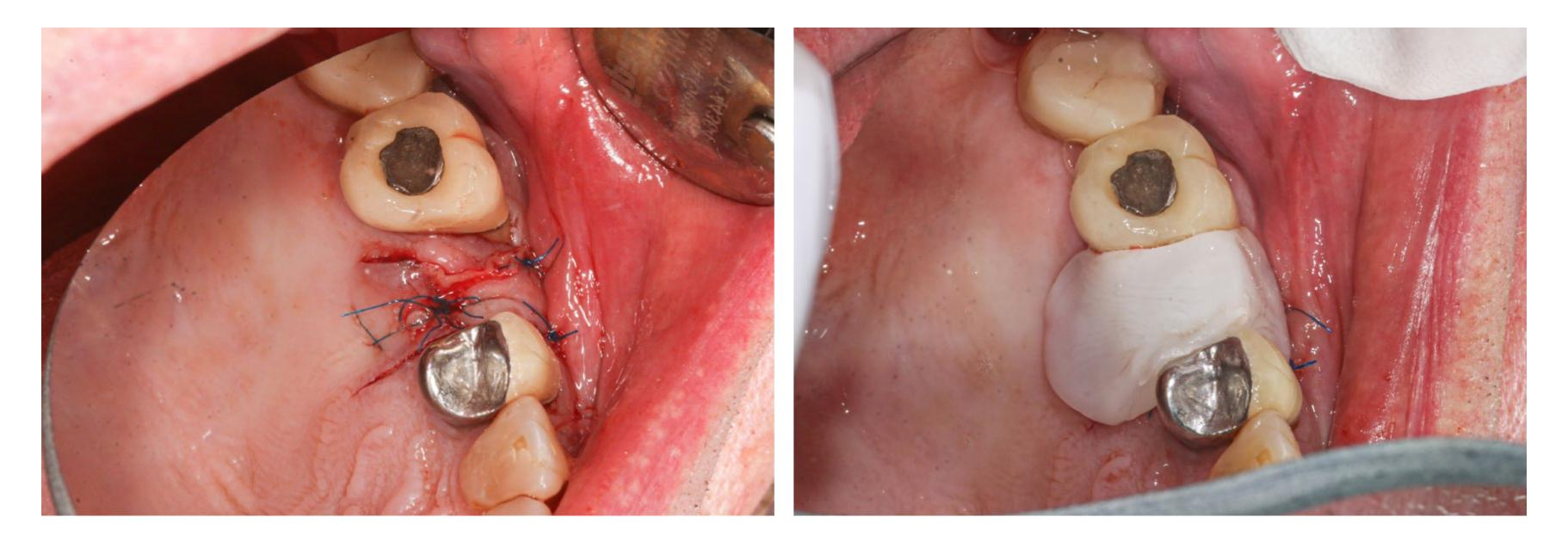



br. Kenneth Van Stralen

Application

Sealing of the extraction socket with membrane

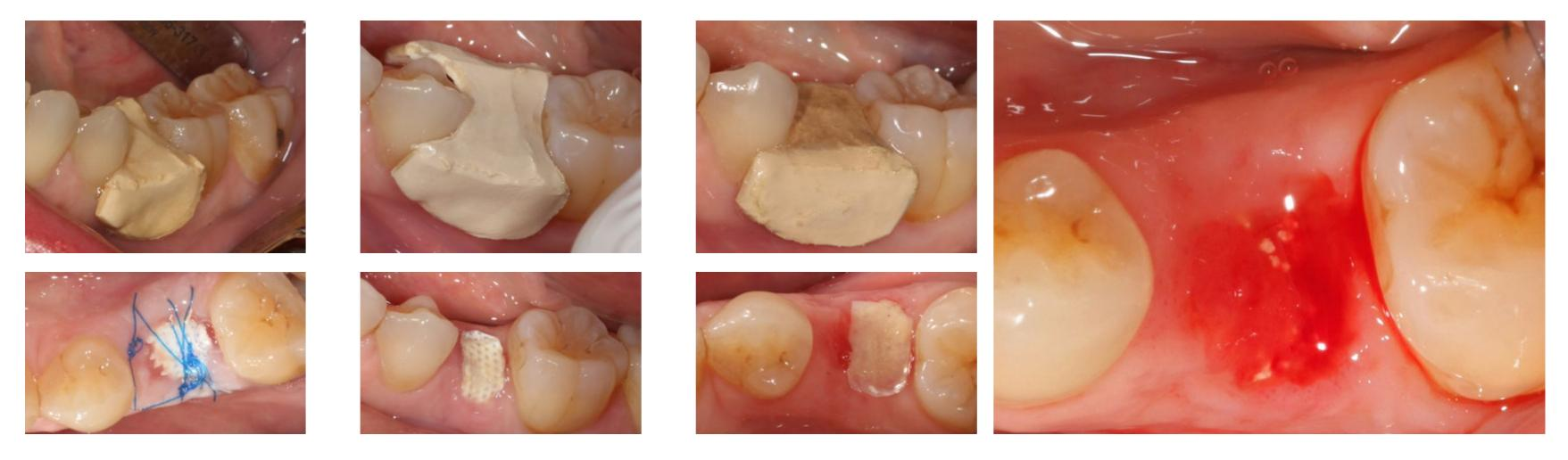

4 days post-operative

3 weeks post-operative

4 weeks post-operative



Application

Sealing of extraction site before implant placement

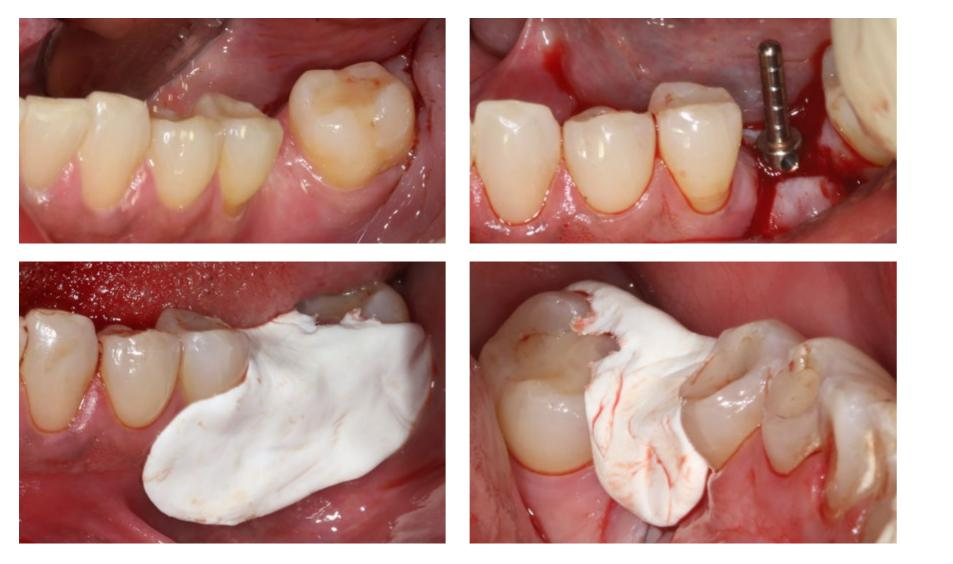

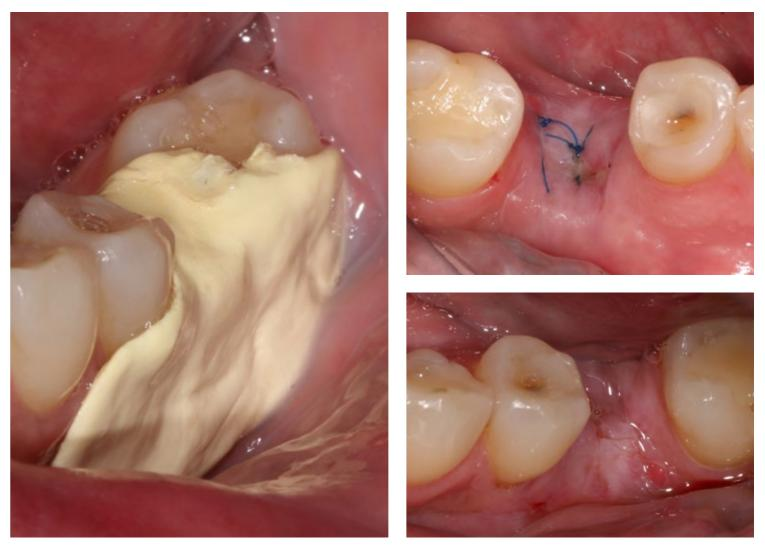

9 days post-operative

Day of surgery



br. Kenneth Van Stralen

Application

Coverage of implant site

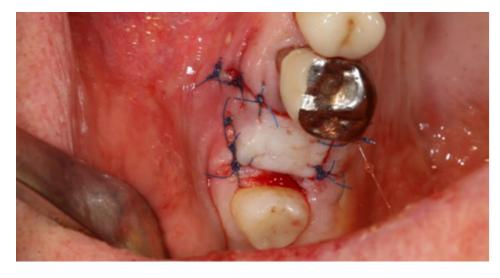

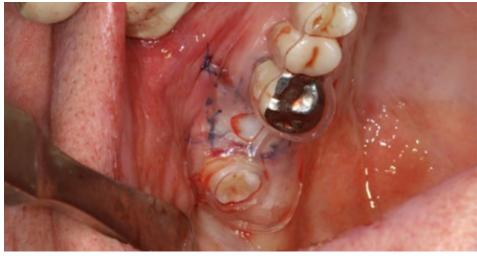

Day of surgery

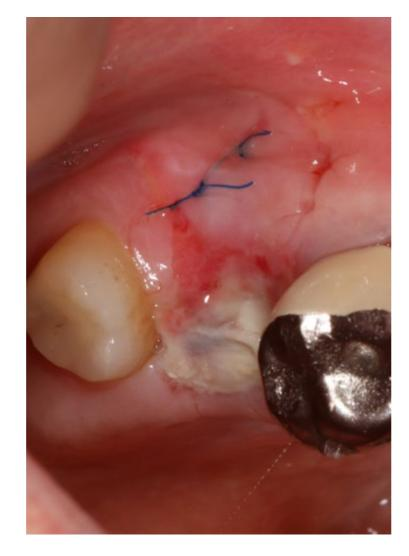

5 days post-operative

4 weeks post-operative

Product used: Elemental Blanks

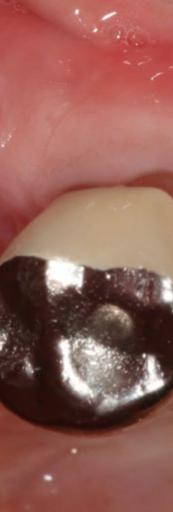

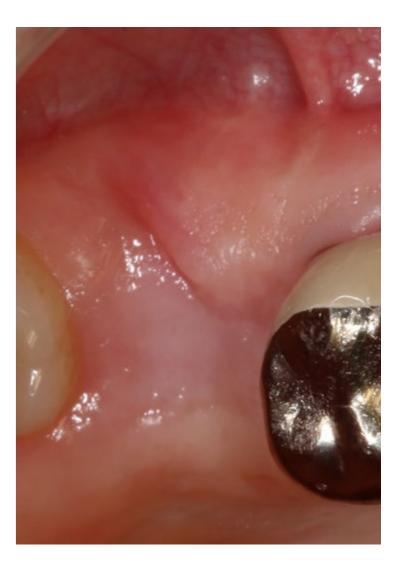

8 weeks post-operative

br. Cleopatra Nacoupulos

Application

Sealing of extraction site after PRF placement

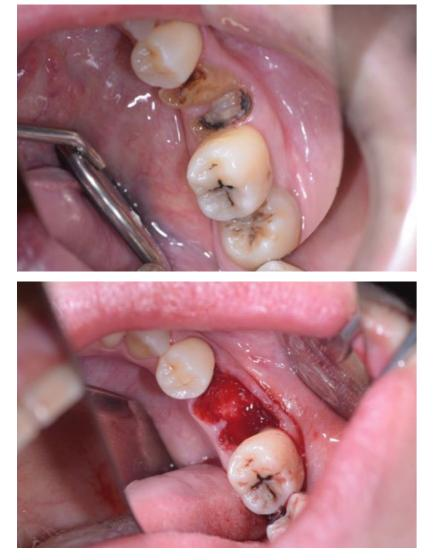

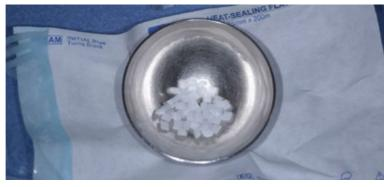

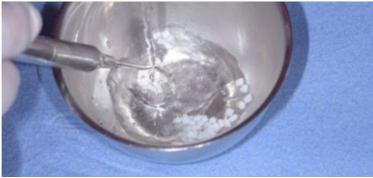

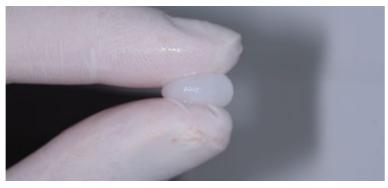

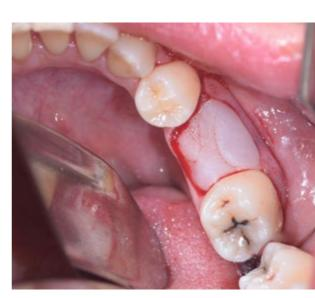

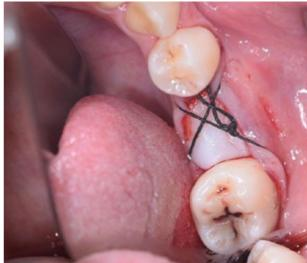

Day of surgery

Product used: Elemental Granulate



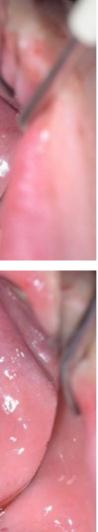

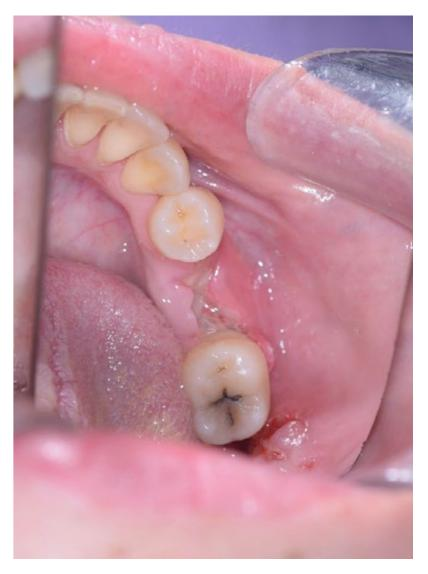

1 week post-operative

br. Mohammed El Farouki

Application Antibacterial coverage of implant sites

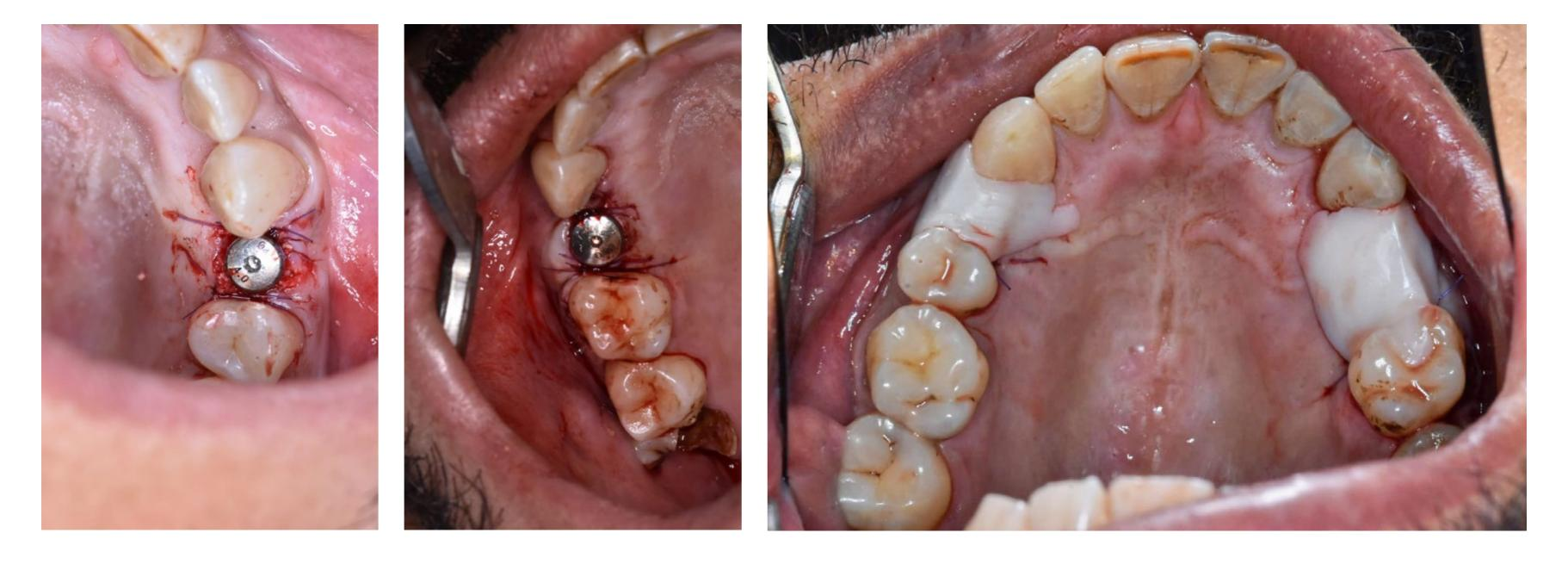



br. Cristiano Caleffi

Application Sealing of the extraction socket

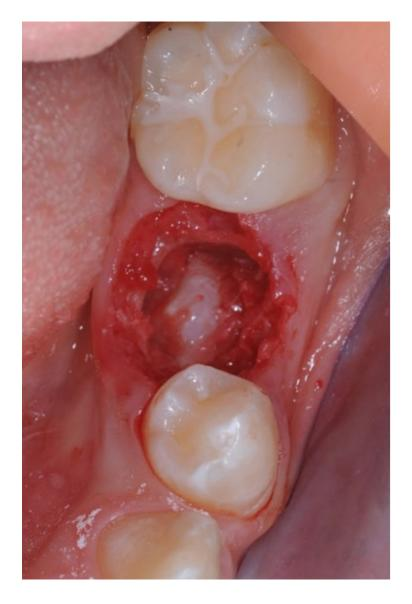

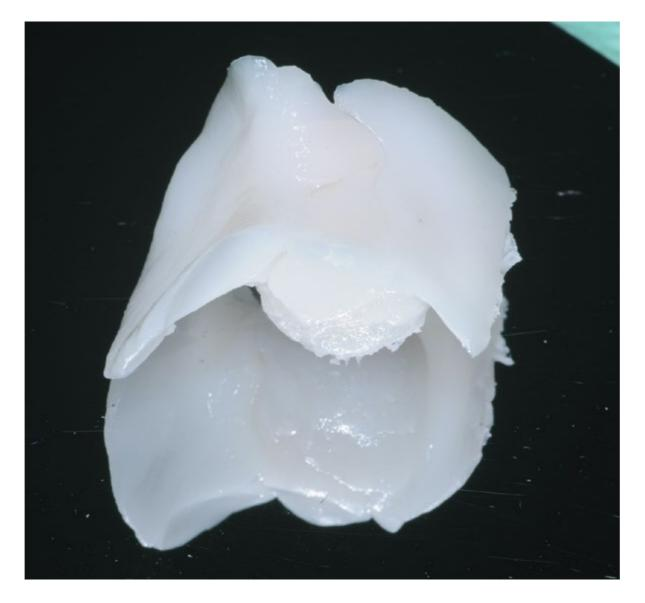

2. Creating socket seal with Elemental granulate

3. Placement of socket seal to protect extraction socket

1. Extraction



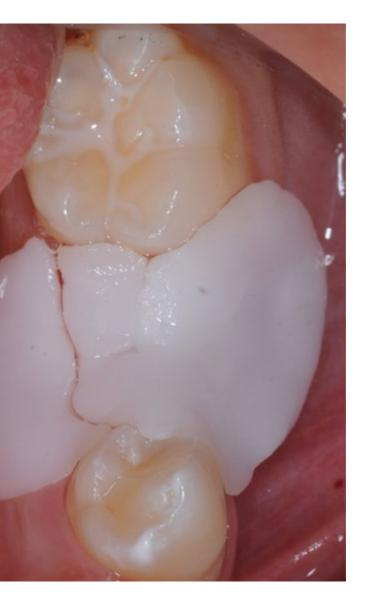

br. Yasmina Miss

Application

Sealing of the extraction socket after bone grafting

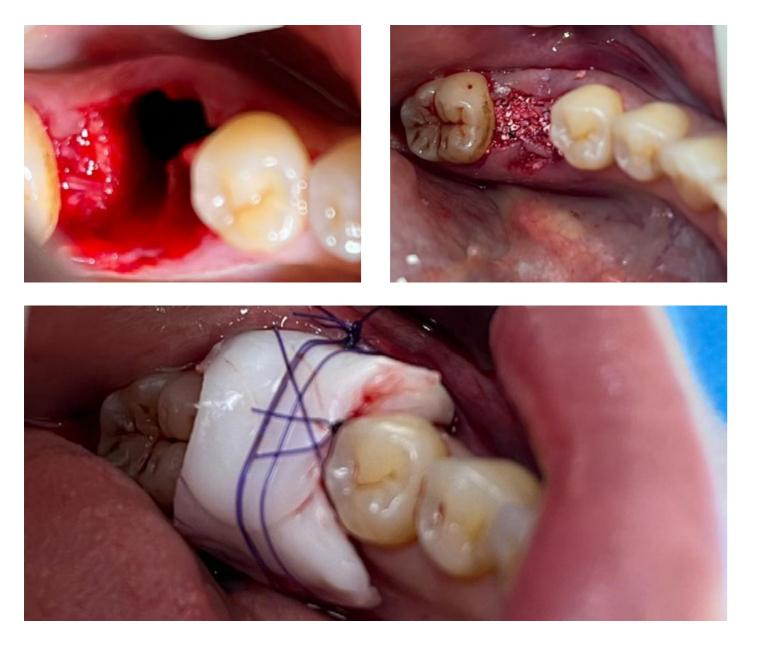

Day of surgery

1. extraction, 2. grafting the extraction socket, 3. sealing the socket with Elemental granulate.

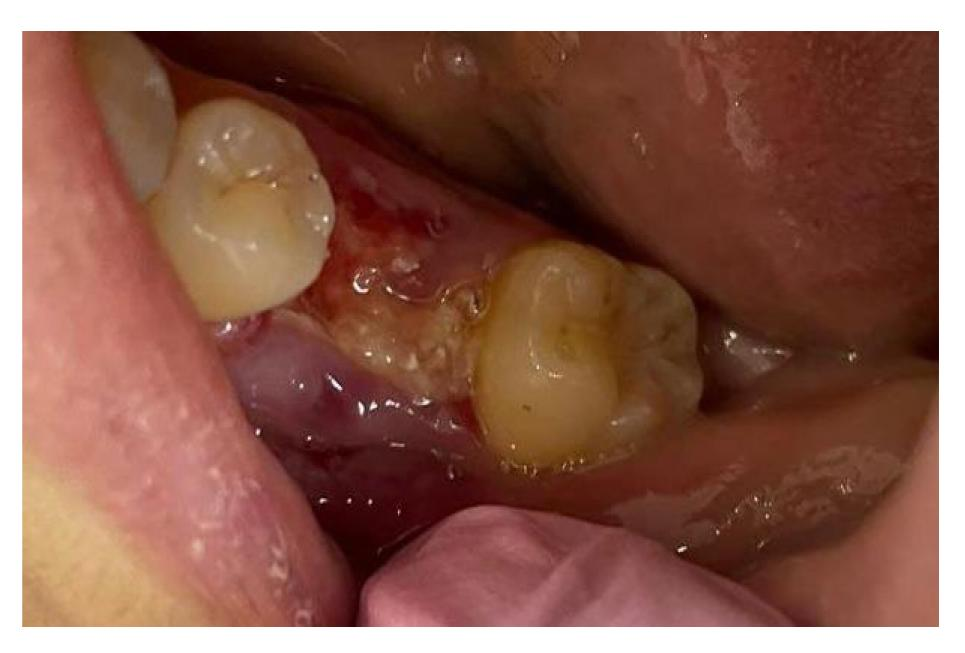

7 days post-operative Grafted socket covered by newly-formed connective tissue.

Product used: Elemental Granulate



Application

Sealing of the extraction socket, temporary prosthesis on top

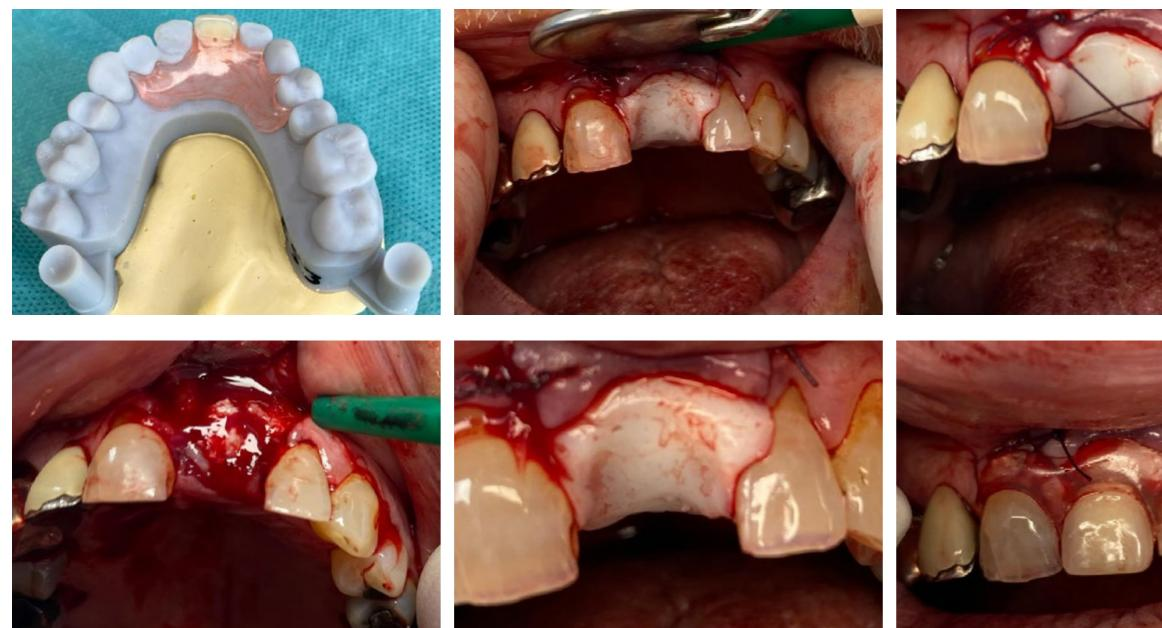

Product used: Elemental Granulate



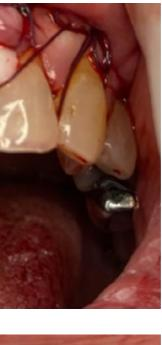

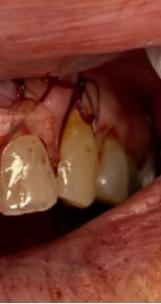

Dr. Marcus Engelschalk

Application Sealing of the extraction socket

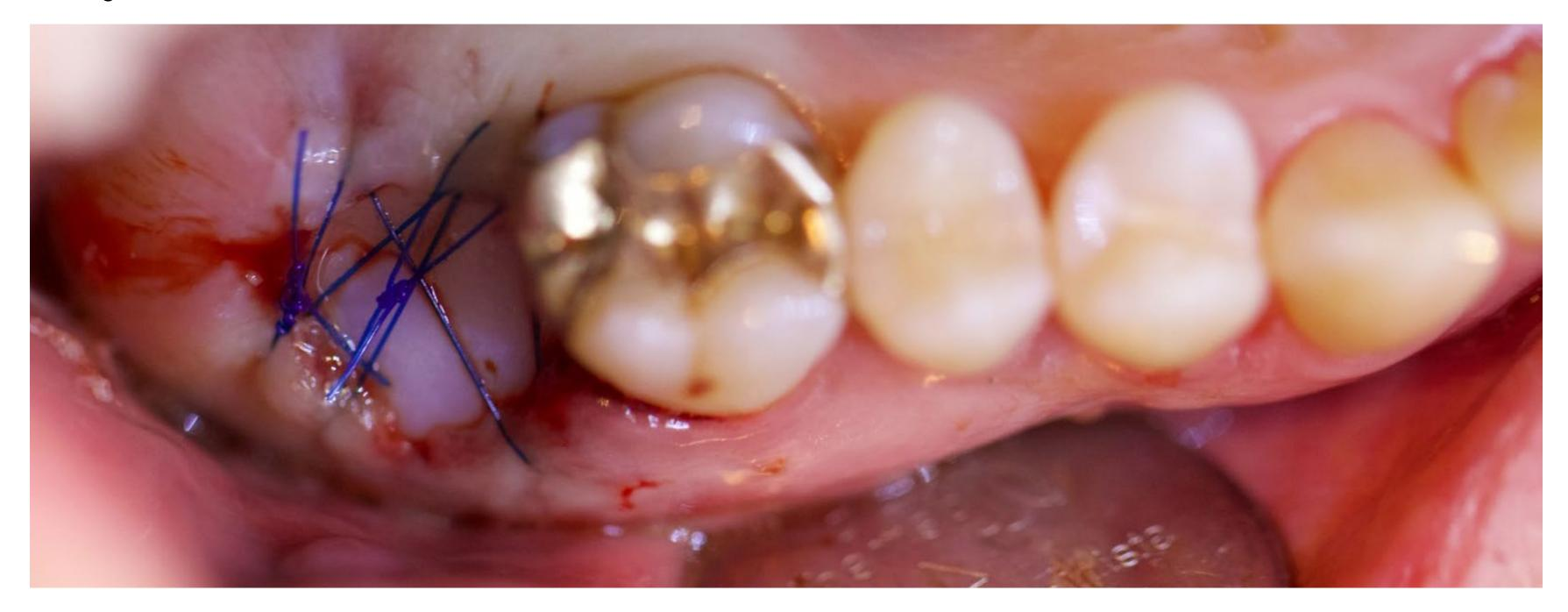





br. Stuart Kilner

Application

Sealing of the extraction socket after bone grafting

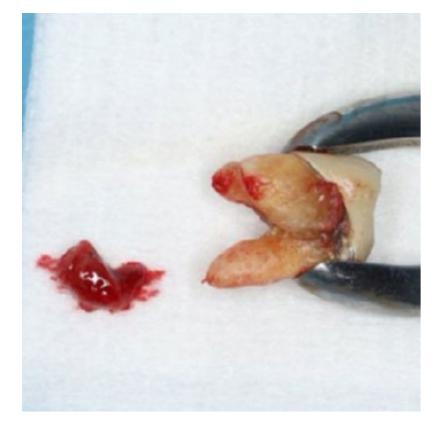

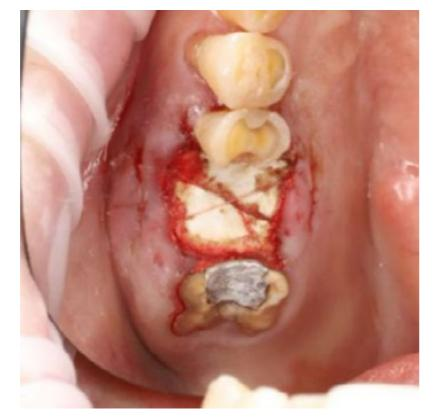

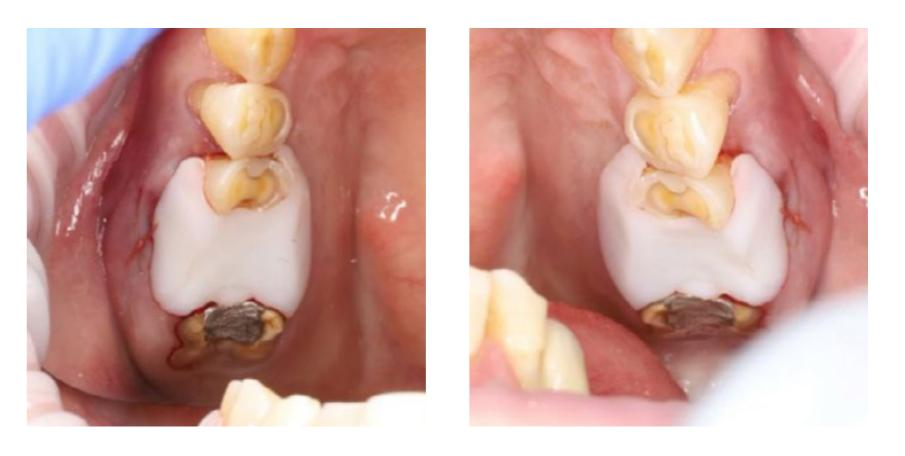





br. Stuart Kilner

Application Sealing of the extraction socket

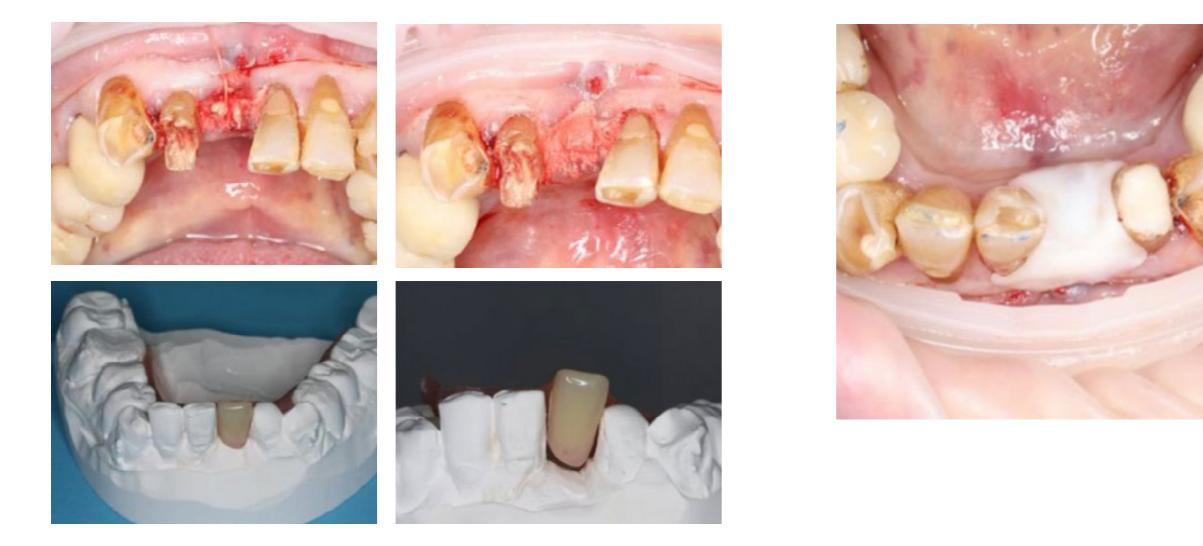



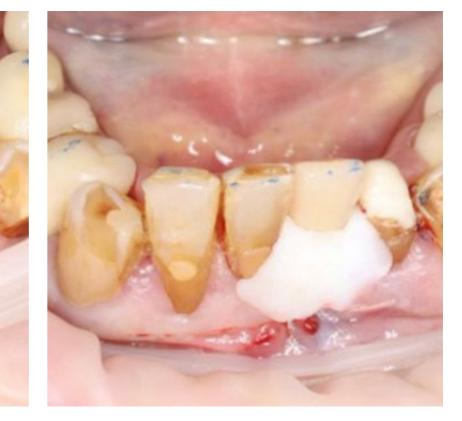



Dr. Stuart Kilner

Application Sealing of the extraction socket

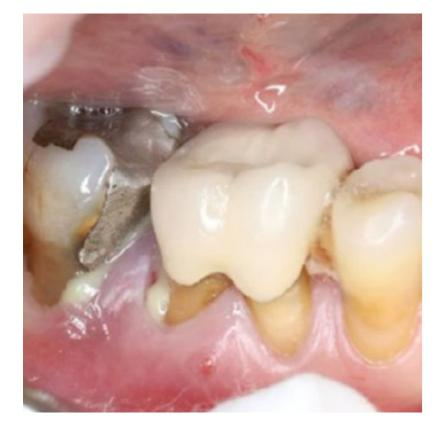

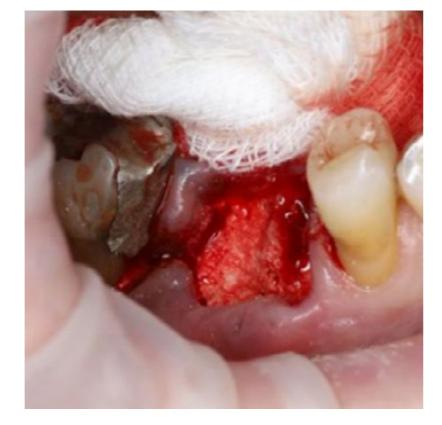

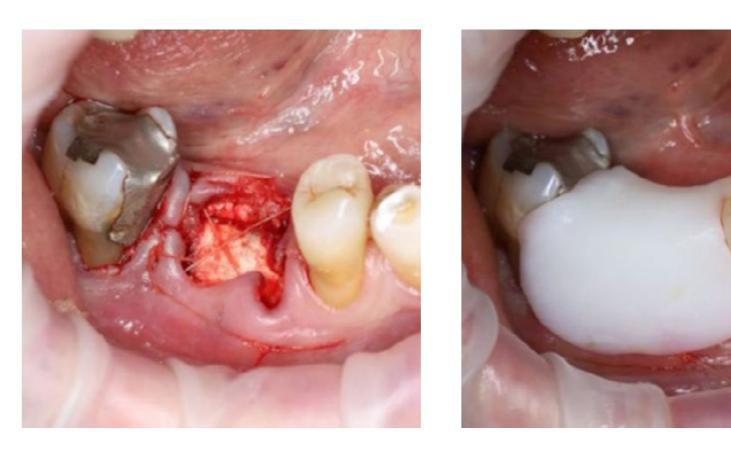





br. Alexandre Rovisco

Application Sealing of the extraction socket

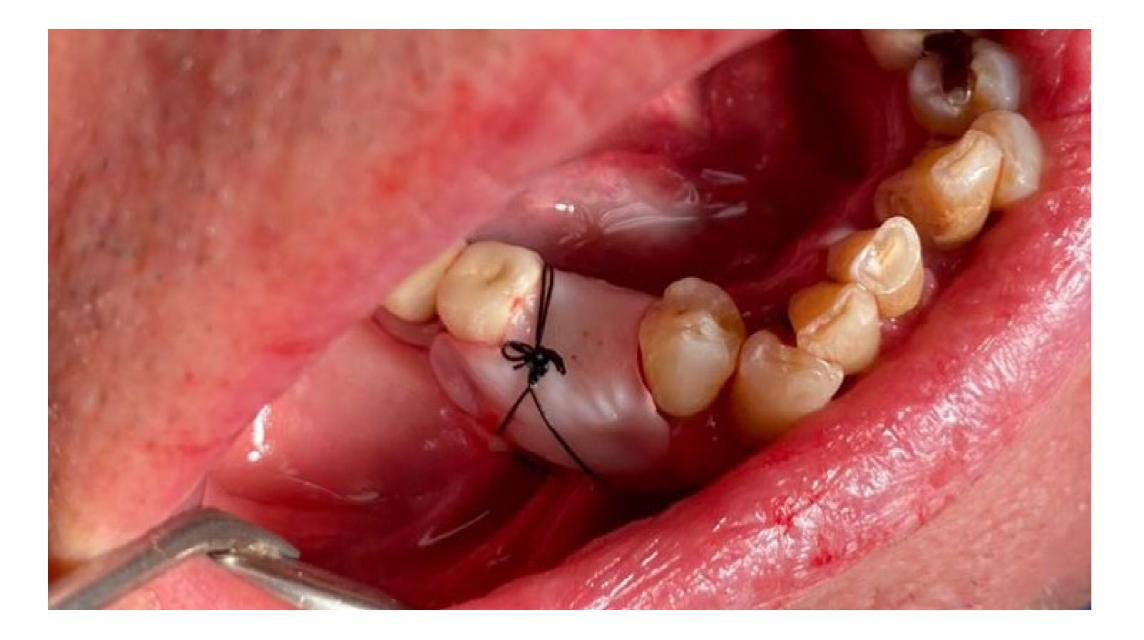



br. Alexandre Rovisco

Application Sealing of the extraction socket

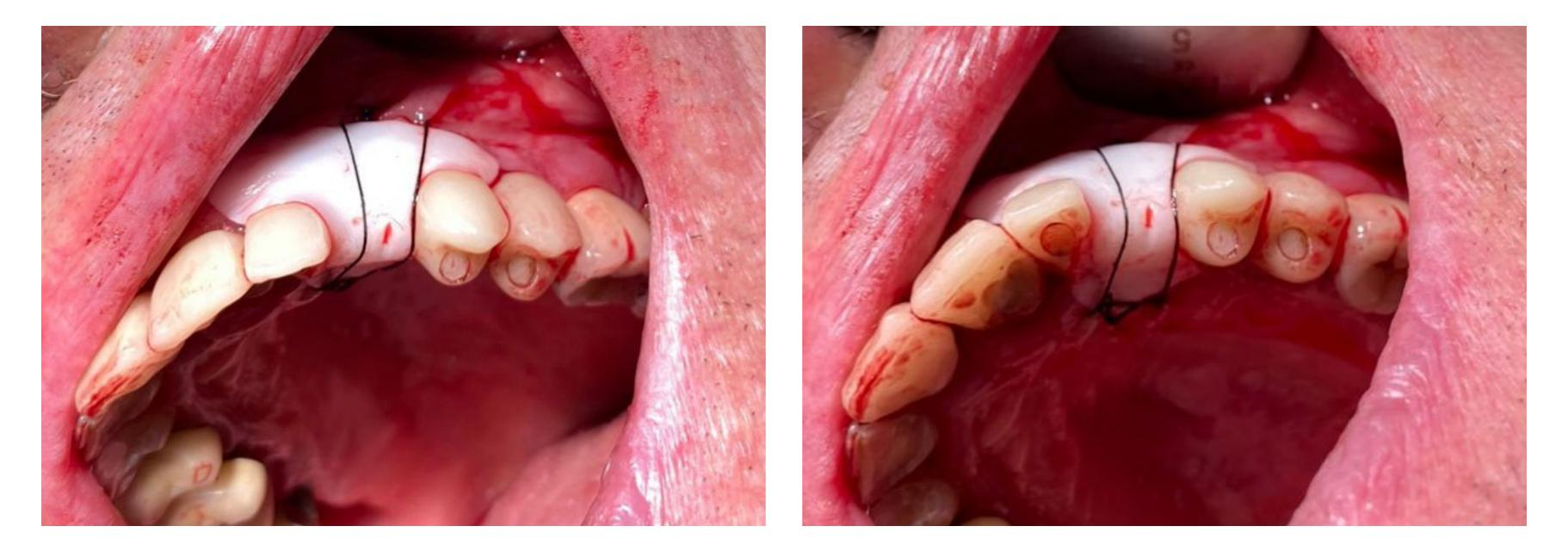



br. Federico Mandelli

Application Sealing of the extraction socket

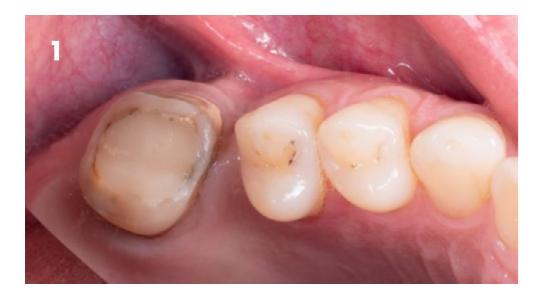

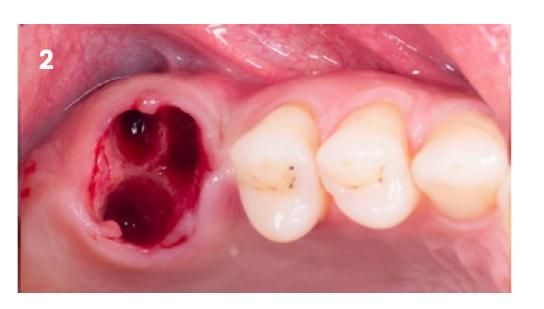

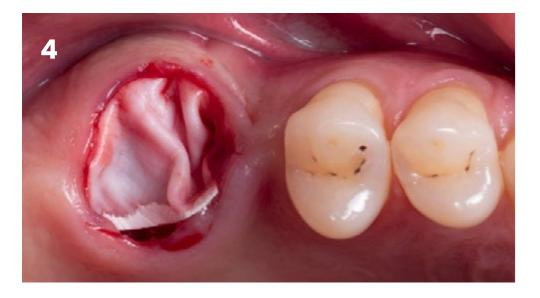

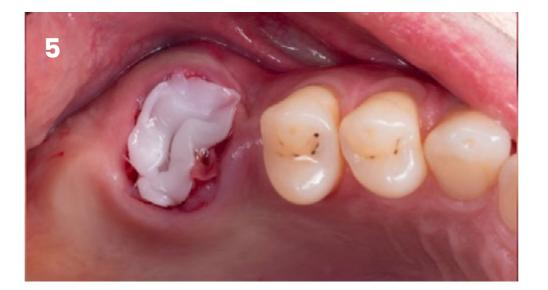

Product used: Elemental Granulate



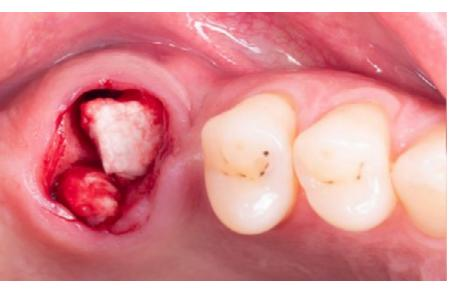

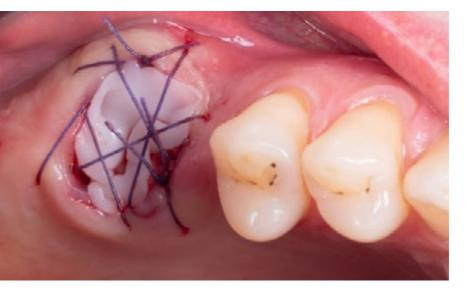

[:



br. Ira Reiz

Application

Sealing of the extraction socket

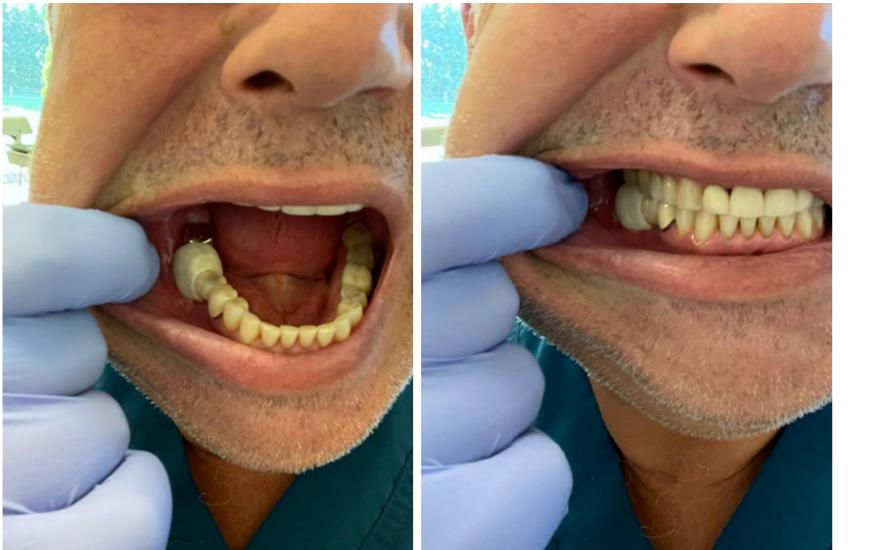

5 days post-operative

"I removed the material, the

Day of surgery

"Yesterday I extracted my 47 (31), I curetted the site, irrigated and placed zenoss bone plug. I suture and Elemental granulate. I feel great, I brushed and rinsed."

Product used: Elemental Granulate



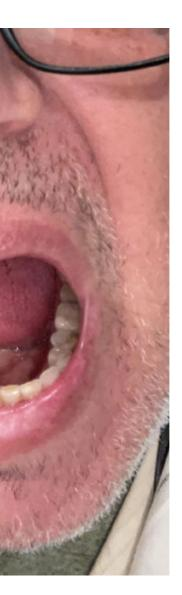

"I removed the material, the site is beautiful, I'm great, no pain."

br. Koromantzos

Application Sealing of the extraction socket

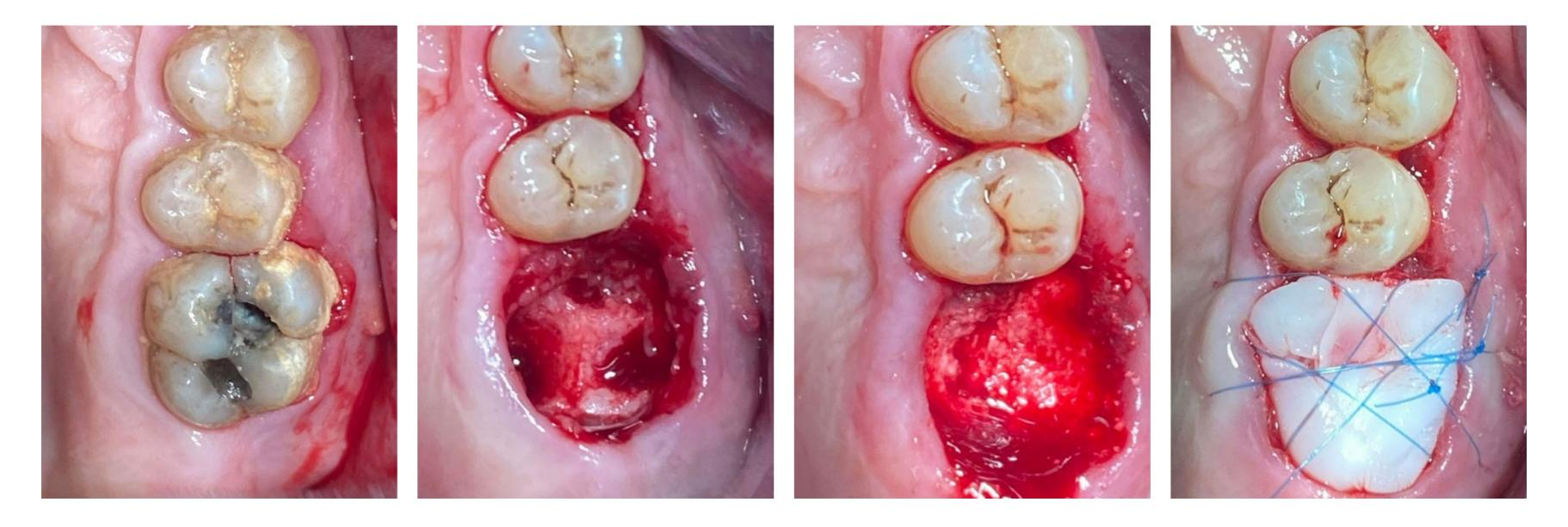

Product used: Elemental Granulate



br. Koromantzos

Application Sealing of the extraction socket

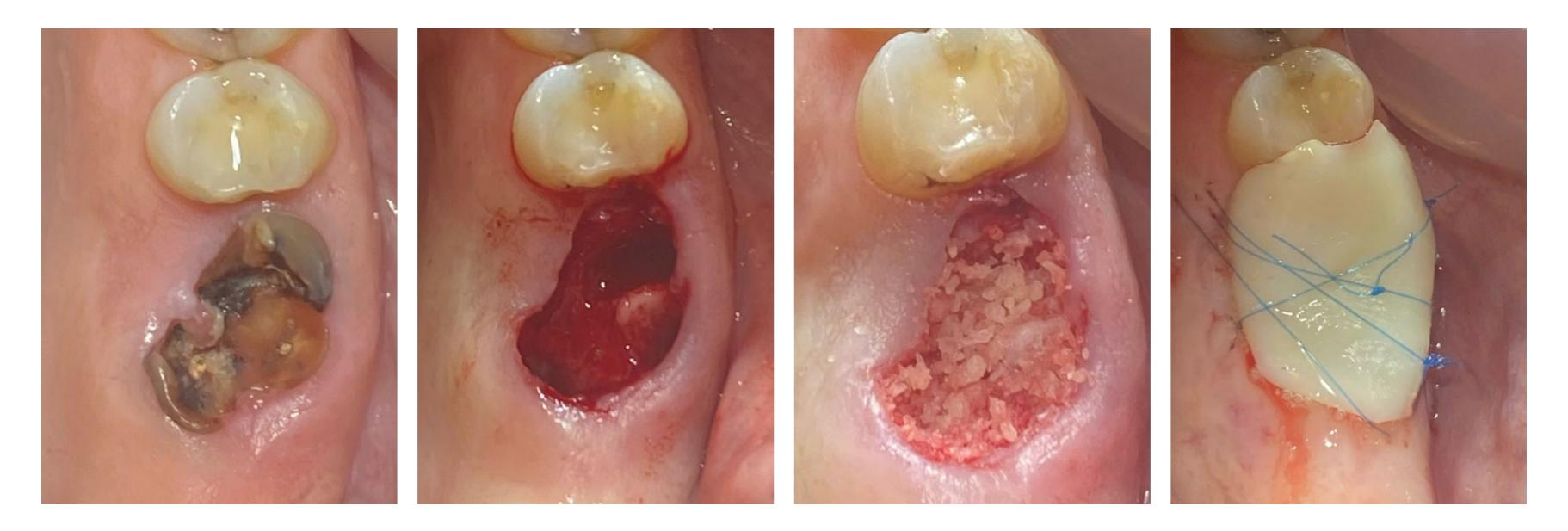



Prof. Wim Teughels

Application Sealing of the extraction socket

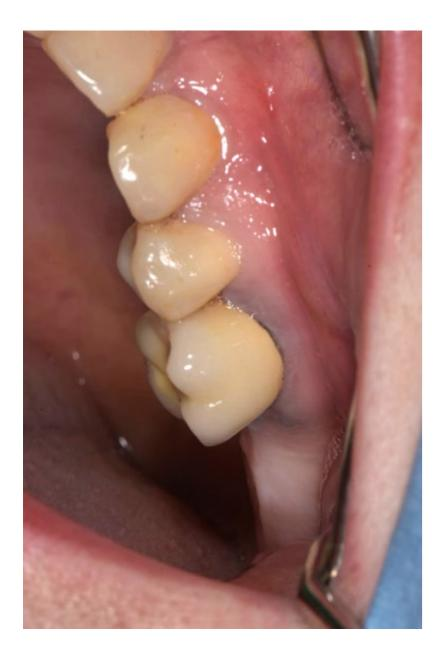

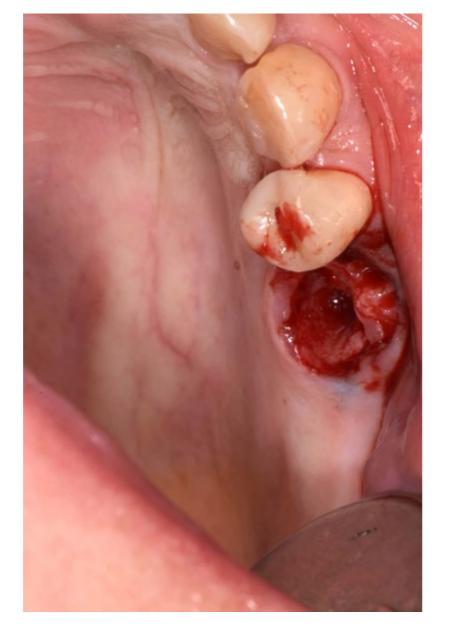

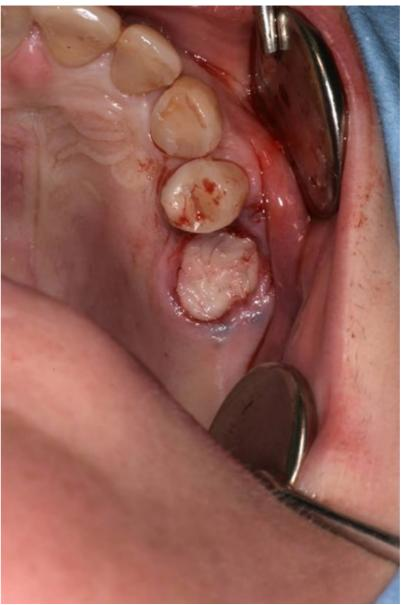

Product used: Elemental Granulate



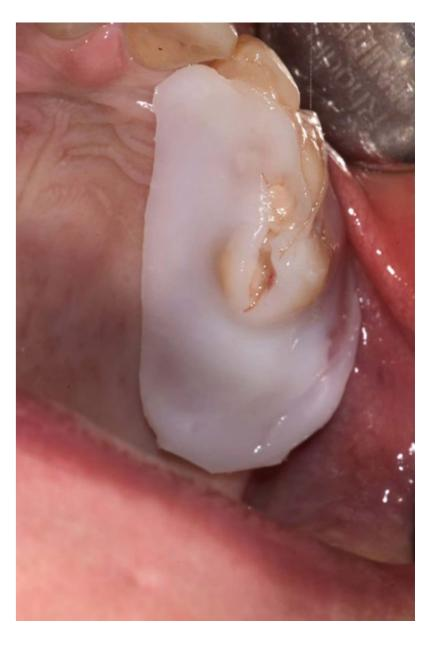

Elemental seal with composite fixation instead of mechanical retention.



Application Sealing of extraction socket after bone grafting

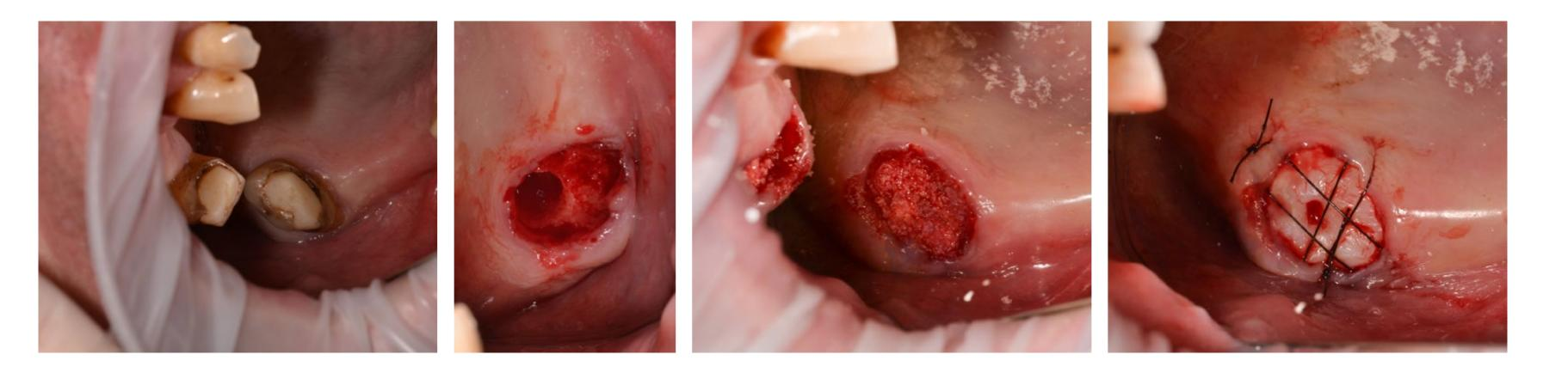



Application Sealing of the extraction socket after PRF placement

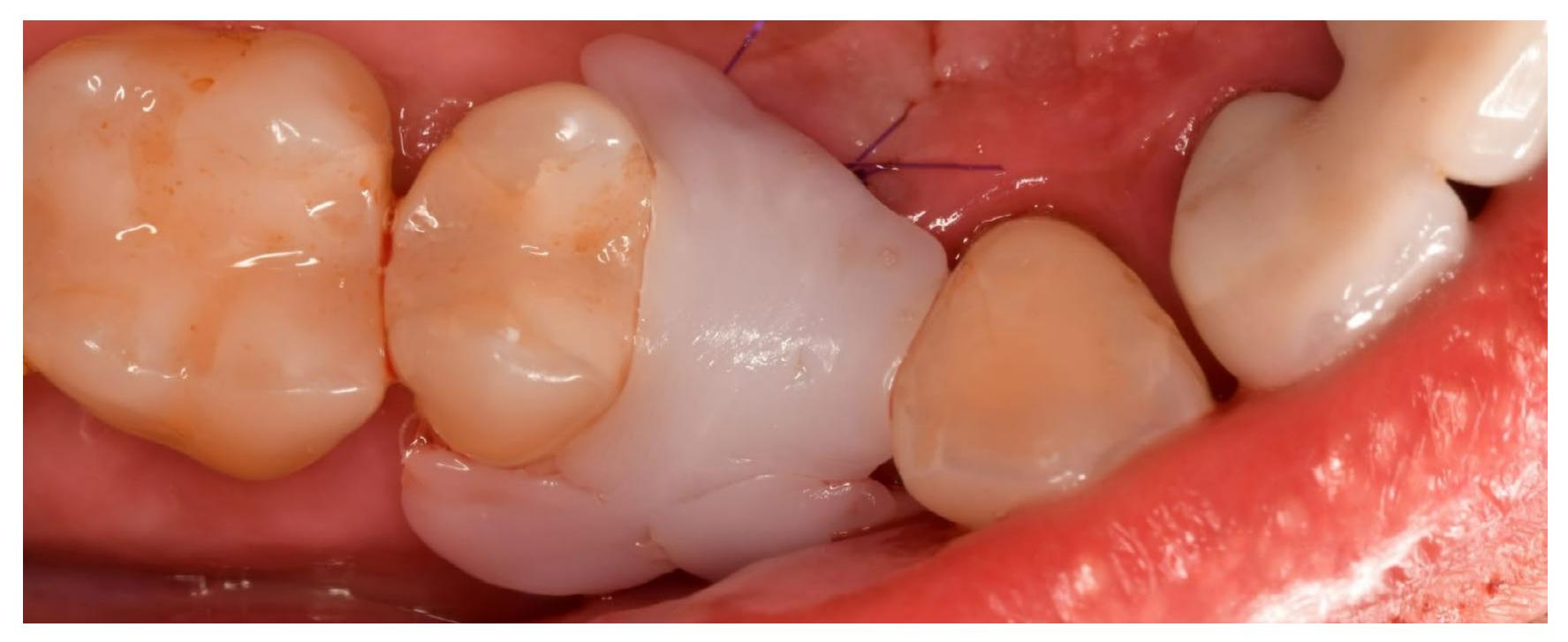

Product used: Elemental Granulate



Dr. Kenneth Van Stralen

Application

Elemental as adjunct to soft tissue healing after PRF placement

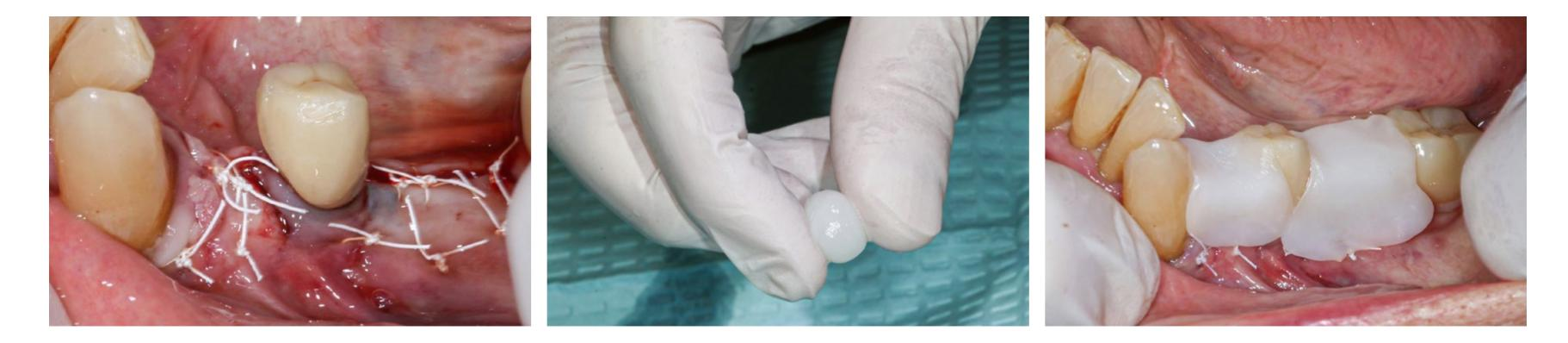



APPLICATION

Palatal stent on donor site after soft tissue harvesting techniques.

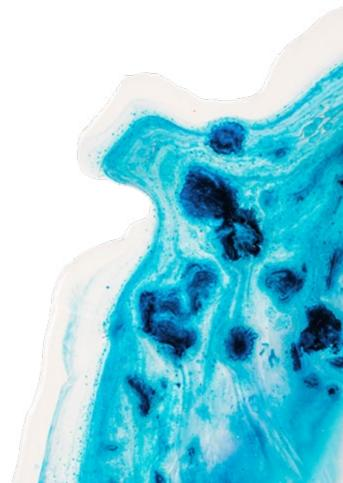



Palatal stent

Techniques for retention

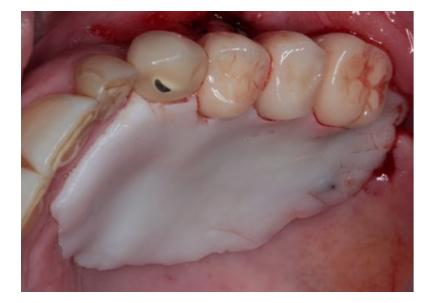

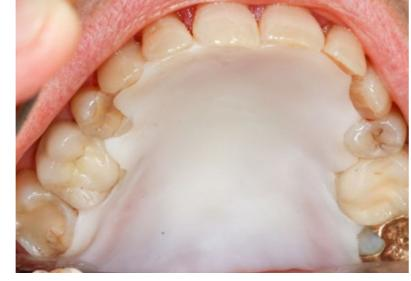

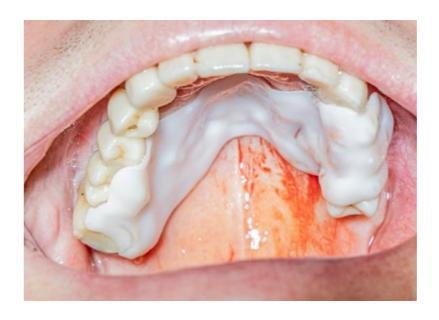

Partial palatalstent, interproximal mechanical retention. With haemostatic agent sutured on the donor site. Full palatal stent, interproximal mechanical retention. No haemostatic agent or suturing on the donor site. Partial palatal stent, combination of mechanical interproximal retention + retention on occlusal & buccal surface of molars. No haemostatic agent or suturing on the donor site.

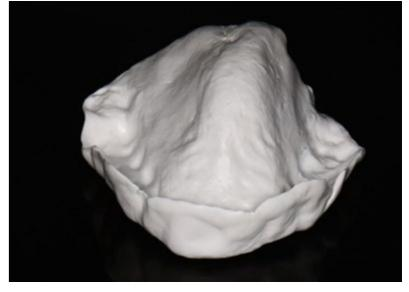

Full palatal stent, mechanical retention over incisal edges and on occlusal surface. No haemostatic agent or suturing on the donor site.

Application

Palatal stent on donor site after soft tissue grafting

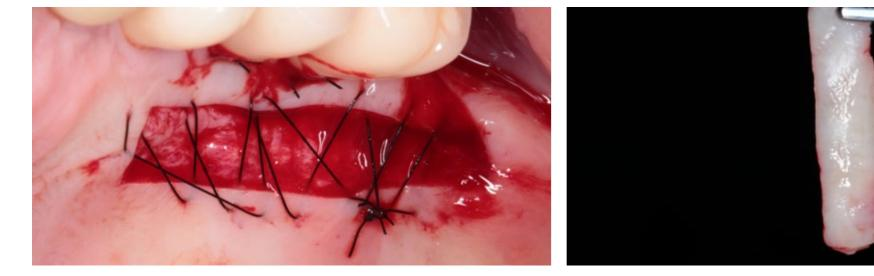

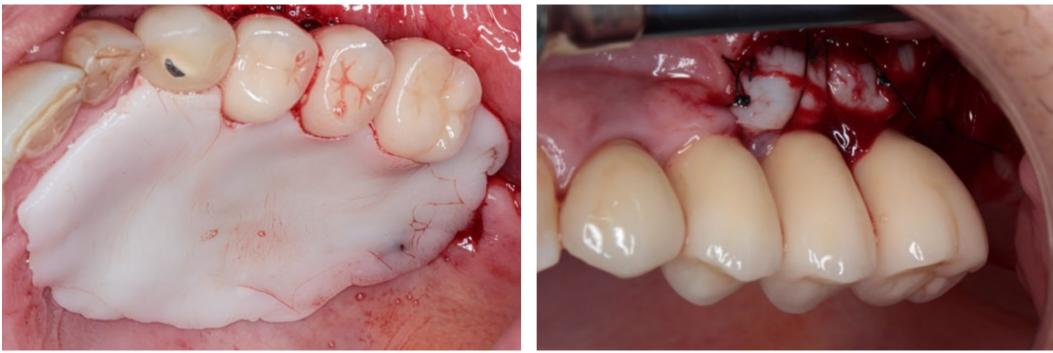

Day of surgery

Product used: Elemental Granulate



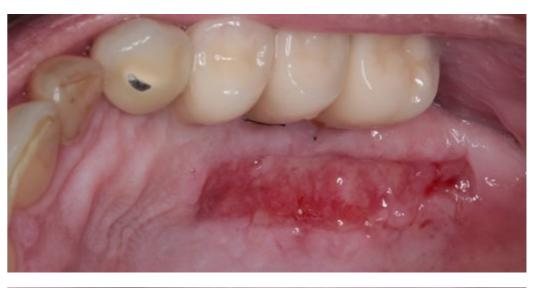

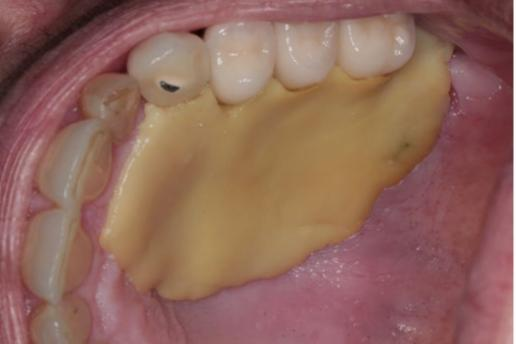

Follow-up

Application

Palatal stent on donor site after soft tissue grafting

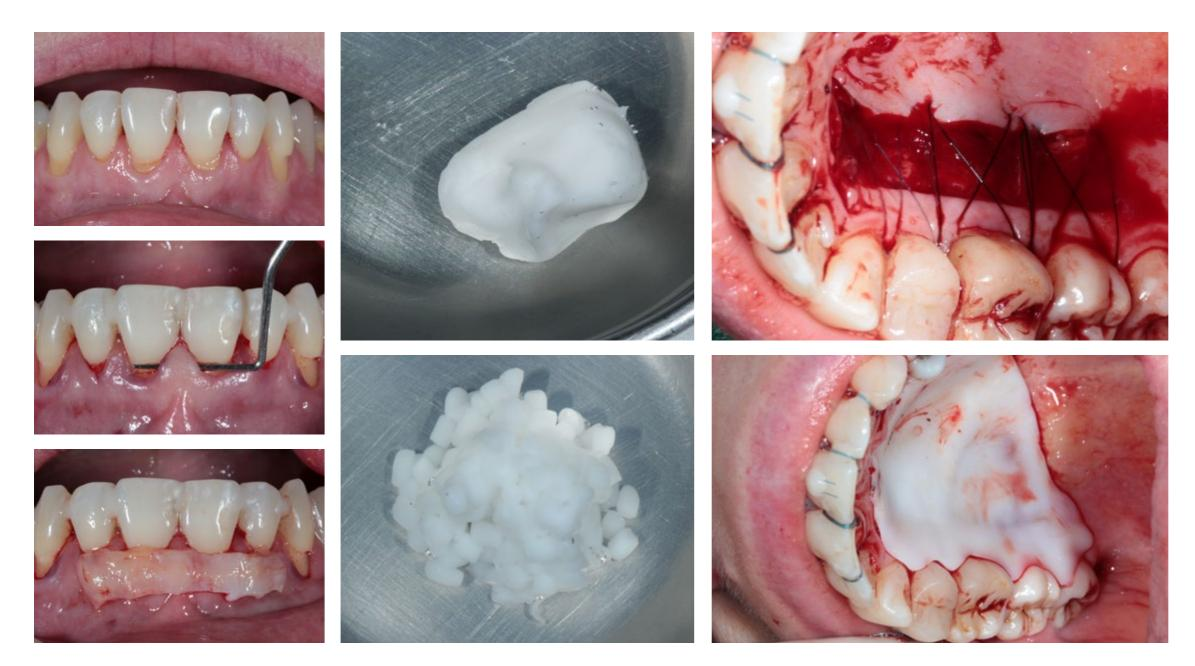

Day of surgery

Product used: Elemental Granulate



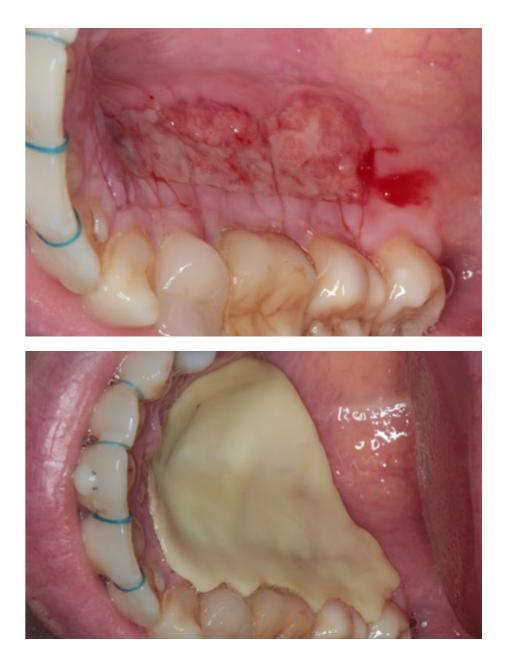

Follow-up



Application

Palatal stent on donor site after soft tissue grafting

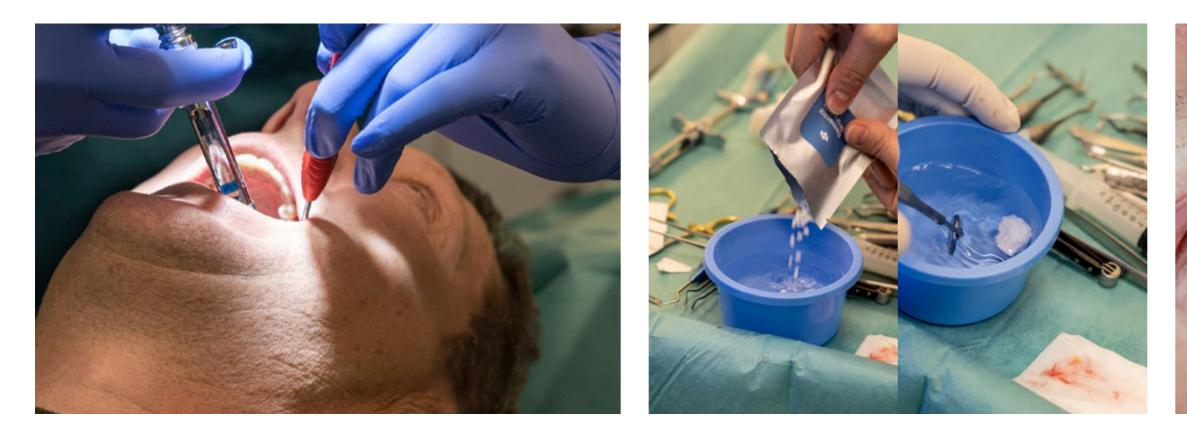

Product used: Elemental Granulate



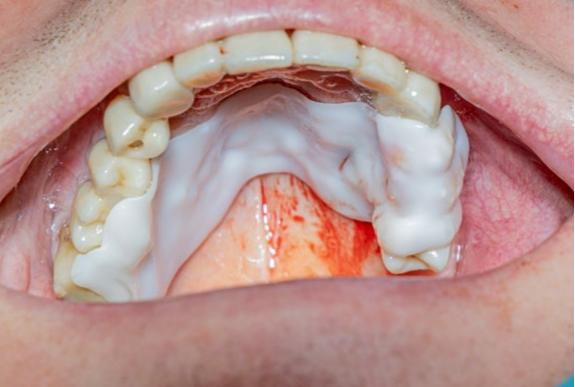



Dr. Rutger Dhondt

Application

Palatal stent on donor site after soft tissue grafting

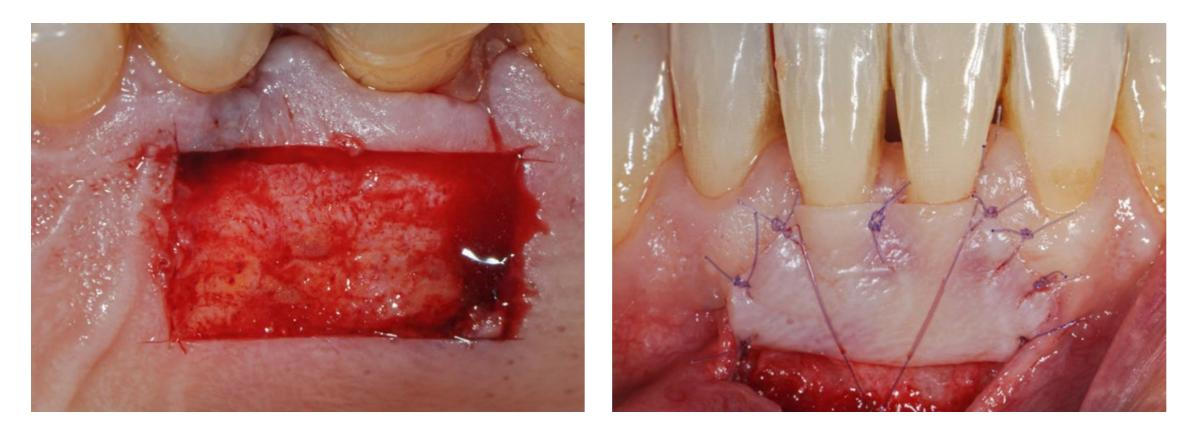



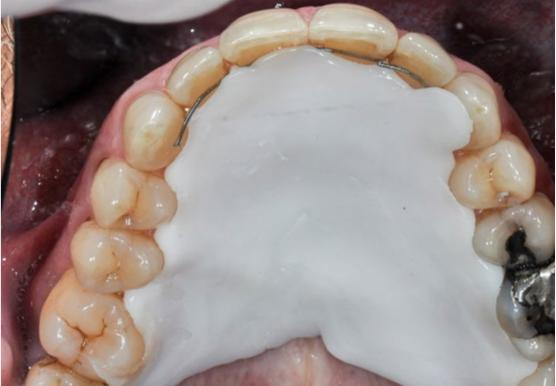

Application

Palatal stent on donor site after soft tissue grafting

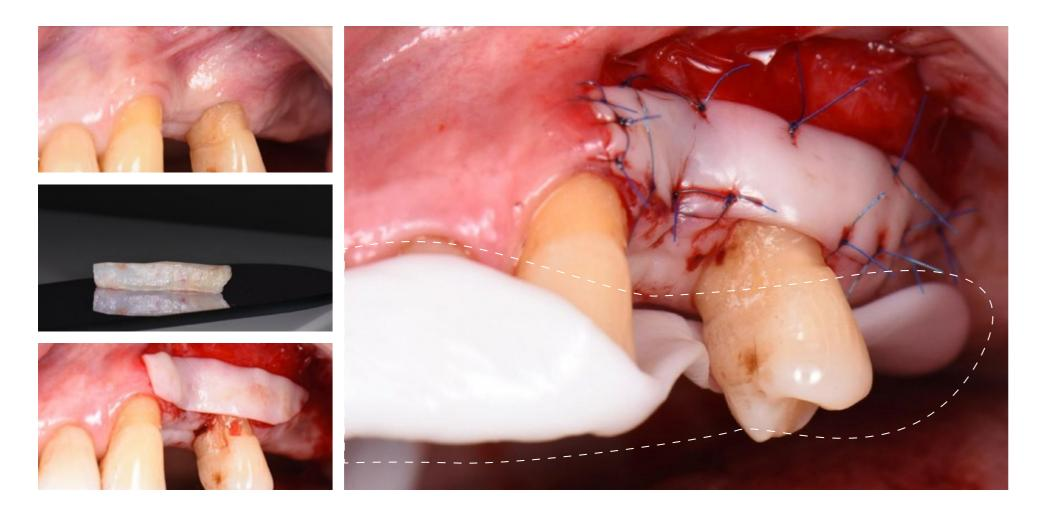

Day of surgery

"Preparation of recepient site, incision at mucogingival border. Apically displaced flap, removal of muscle tissue. Sutured apically with serafast 6-0. Harvesting donor site: Q2, no sutures used, Elemental granulate only. Adaptation FGG. Sutured FGG at the level of receptor site with Seralene 6-0. At the level of the recipient site, I made the stent go behind the tooth so that the stent would not get in the way of the sutures. This way, I also avoided the patient touching the graft in case he wanted to take out the stent."

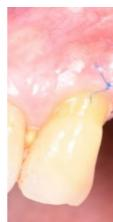

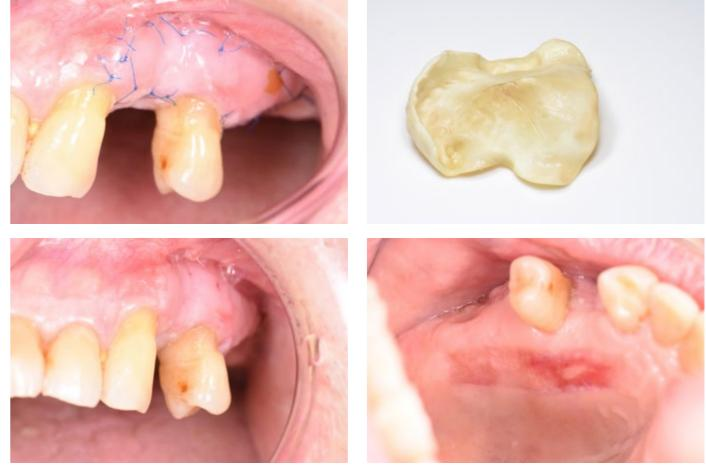

10 days post-operative

"10 days post-op after Free Gingival Graft at the level of implant site 24 and element 25. Phenotype modification. Patient barely took out the stent for 10 days (see discoloration of material). Furthermore, patient reported no post-operative pain."



br. Alexander De Greef

Application

Adaptive prosthesis as donor site stent

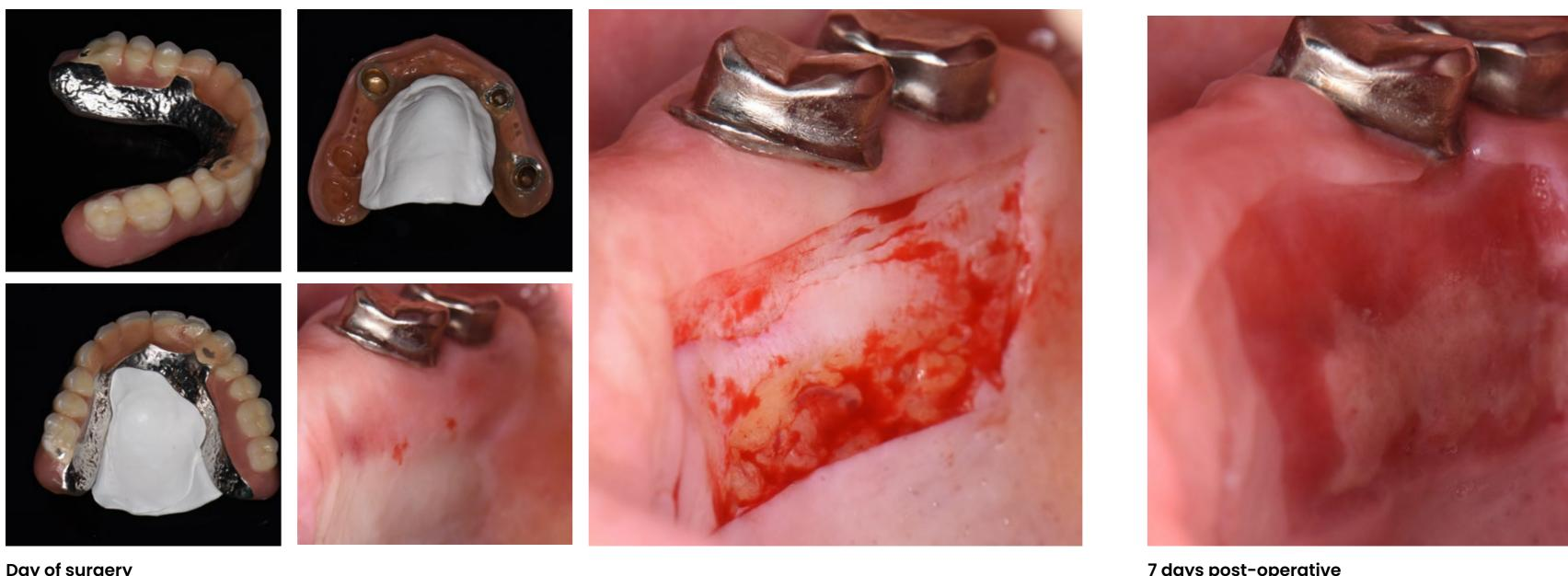

Day of surgery

Using the Elemental granulate, Dr. De Greef made an extension of the patient's prosthesis, creating an adaptive prosthesis. This way, the patient could keep on wearning her prosthesis while covering the donor site wound with the granulate material. The extension was made in such a way that the patient could remove it herself after the recommended 7 days.

Product used: Elemental Granulate



7 days post-operative

Healing of the donor site, no post-operative pain reported by the patient.

br. Alexander De Greef

Application

Palatal stent on donor site after soft tissue grafting

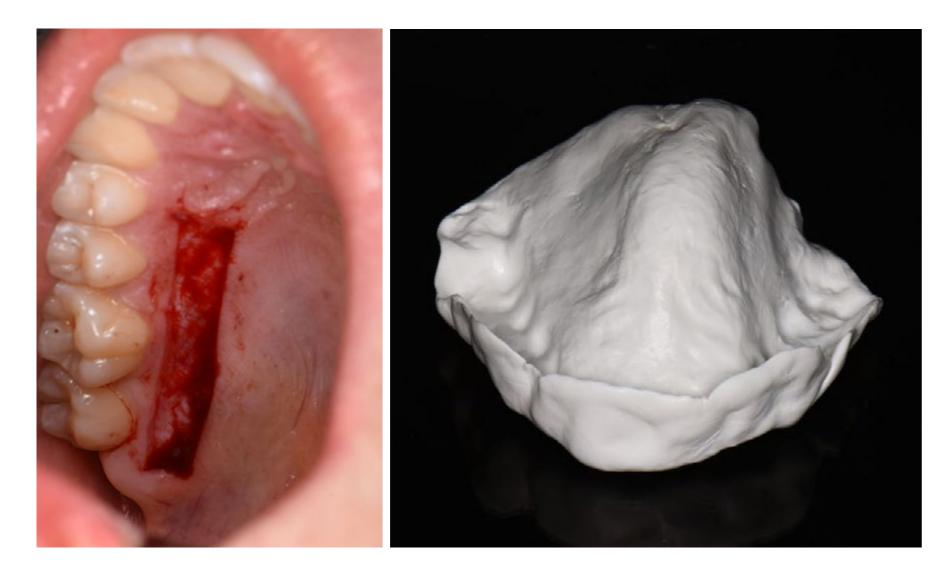

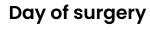

Free Gingival Graft, chairside fabrication of the stent, placement and hardening in situ.

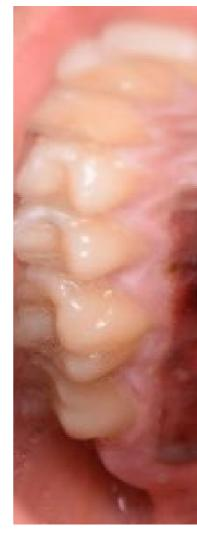

3 days post-operative

Healing of the donor site, no post-operative pain reported.

Product used: Elemental Granulate



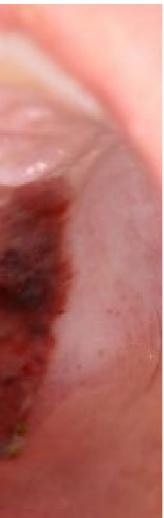

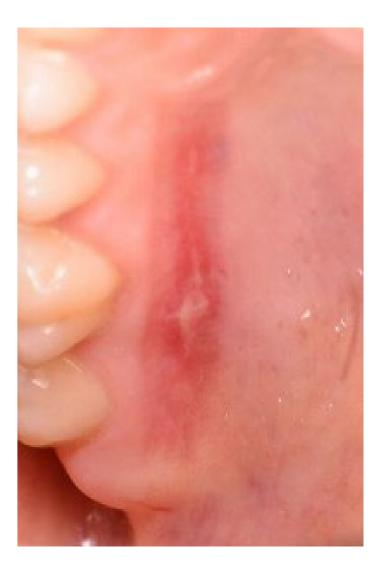

t**ive** te no post-operativ

10 days post-operative

Healing of the donor site, no post-operative pain reported.



Application

Palatal stent on donor site after soft tissue grafting

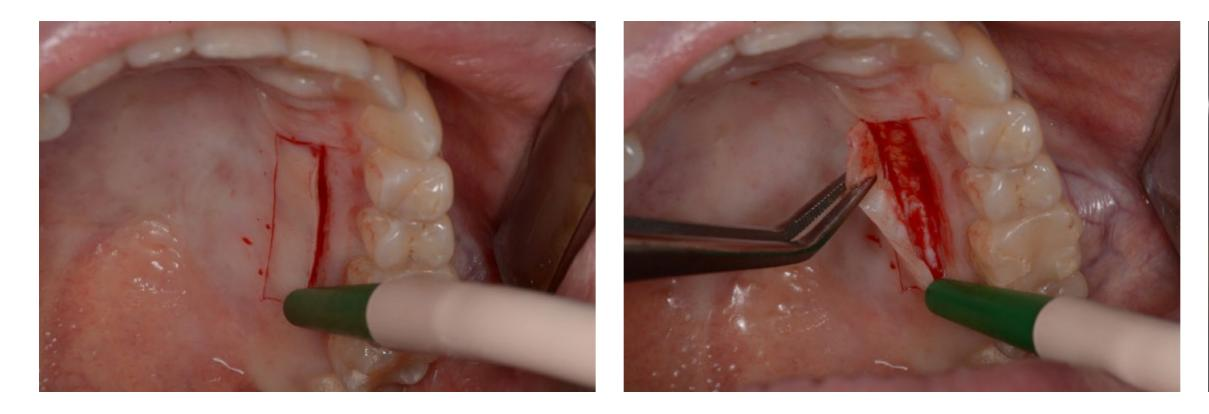

Product used: Elemental Granulate



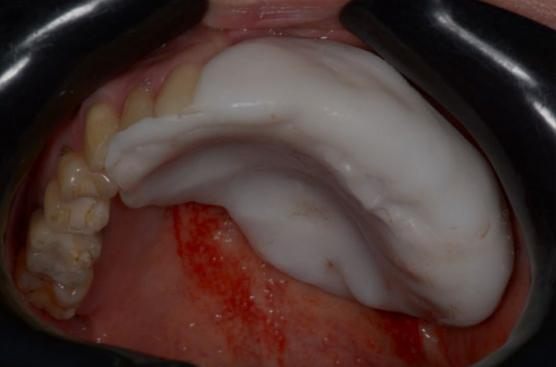

elemental[®] Dr. Yin Hui

Application

Day of surgery

Palatal stent on donor site after soft tissue grafting

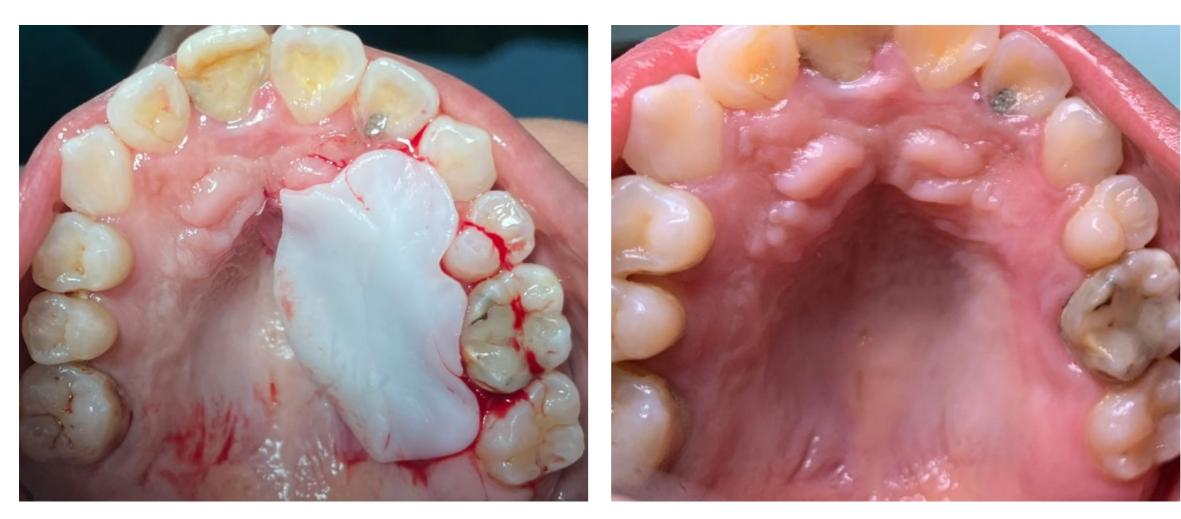

1 month post-operative

Product used: Elemental Granulate



"What surprised me was the retention of the polymer on the palate. It actually stayed on until the 3rd day when my patient decided to remove it herself due to the pressure on the wound.

The good thing about this polymer stent is that it really helps with haemostasis and it can be made easily chairside. The only problem, according to my patient, is it shouldn't be worn for more than 2 days as it gets uncomfortable with post-op oedema.

Is it something I would use in the clinic? Definitely for mucogingival procedures as it saves the trouble of making an acrylic plate."

å Dr. Delia Irani

Application Palatal stent on donor site after soft tissue grafting

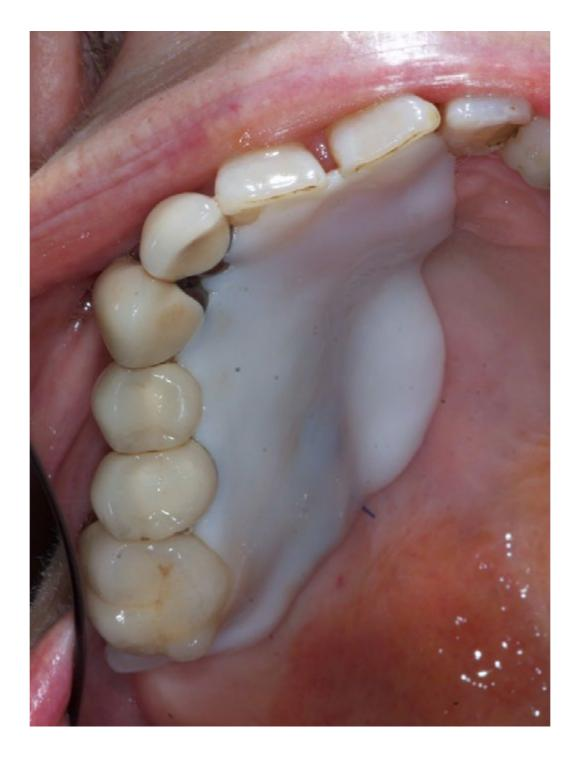



Application

Palatal stent on donor site after soft tissue grafting

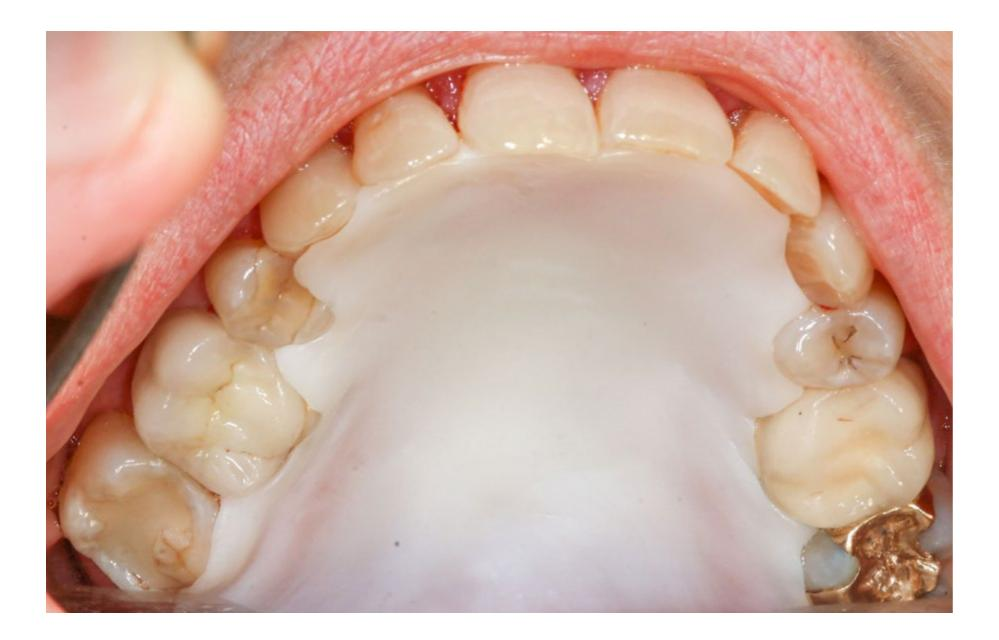



br. Peter Brabant

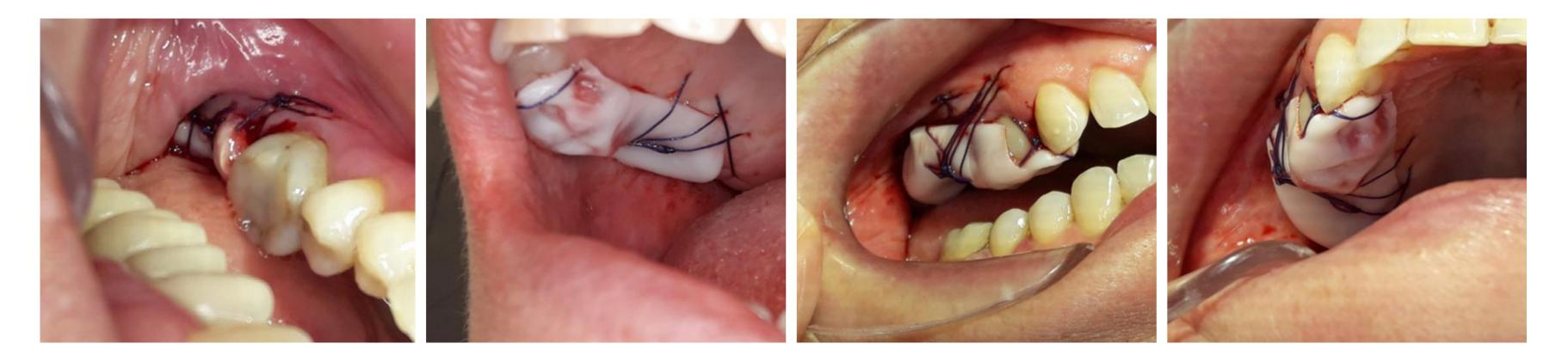



APPLICATION

Antibacterial wound barrier on surgical sites



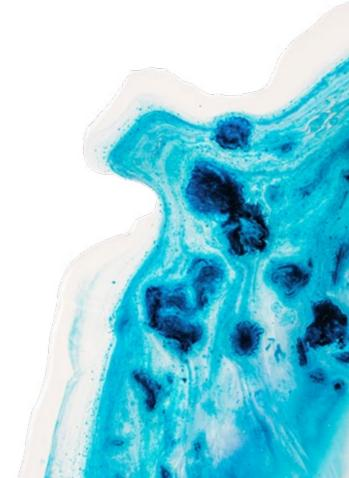

å Dr. Fabio Manuel Filannino

Application

Mechanical antibacterial coverage of surgical site

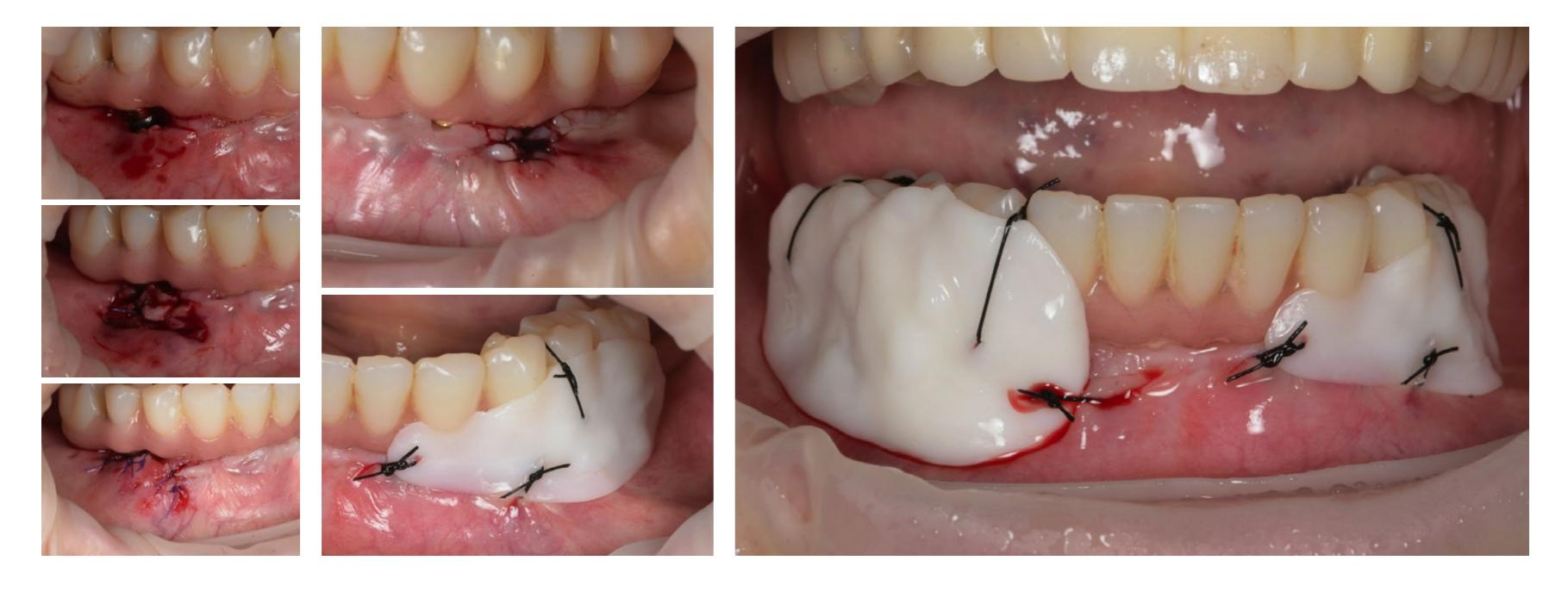



Application

Mechanical antibacterial coverage of surgical site

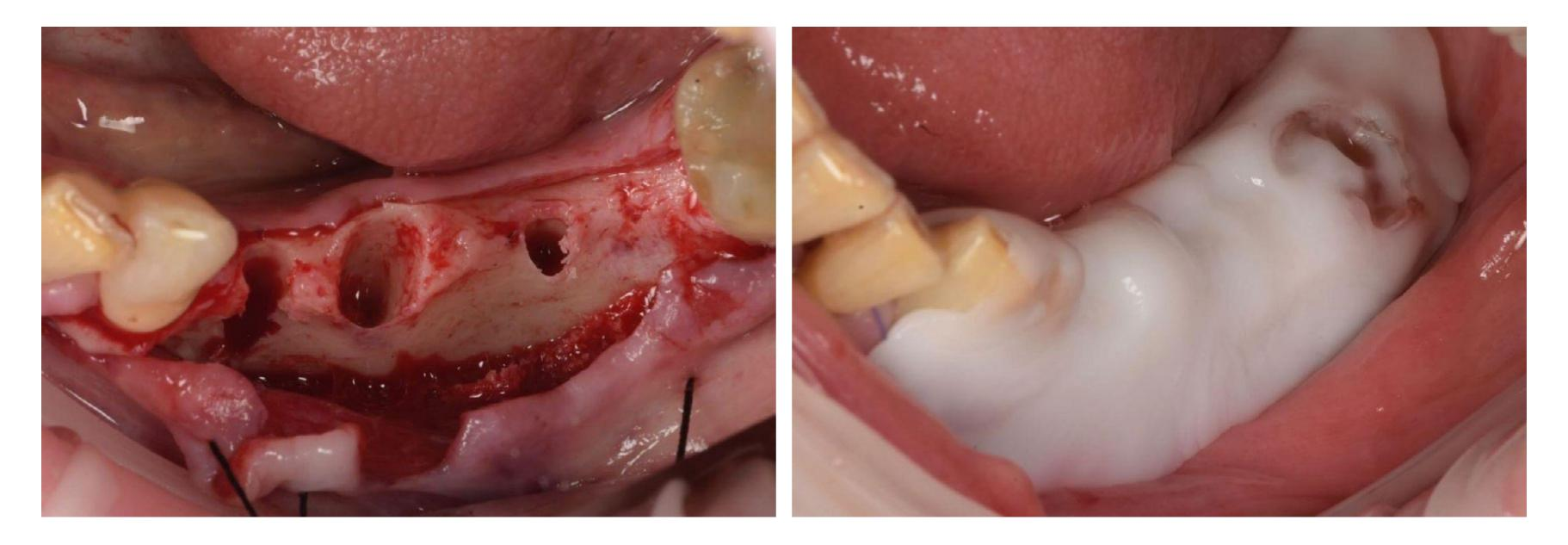



br. Pierre Michel Le Prado

Application

Mechanical antibacterial coverage of surgical site

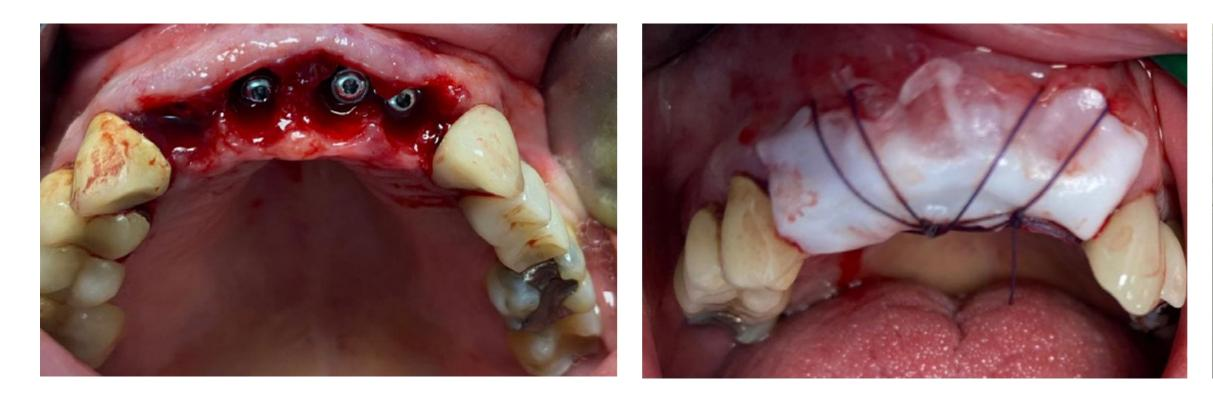

Product used: Elemental Granulate



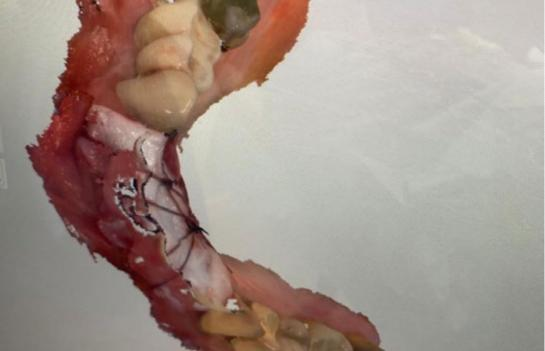

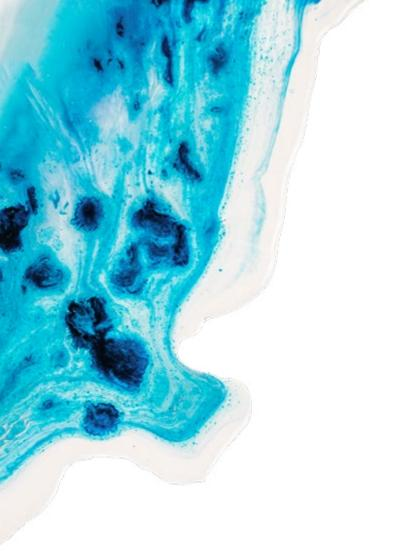

APPLICATION Denture Relining

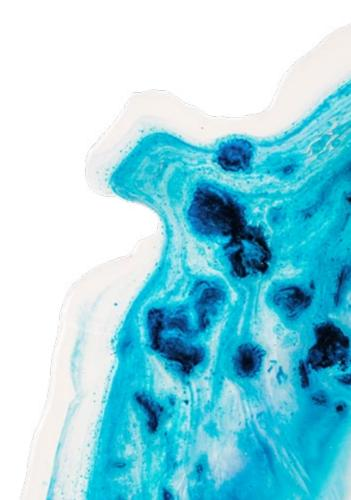



br. Andrew Johnson

Application Antibacterial denture relining

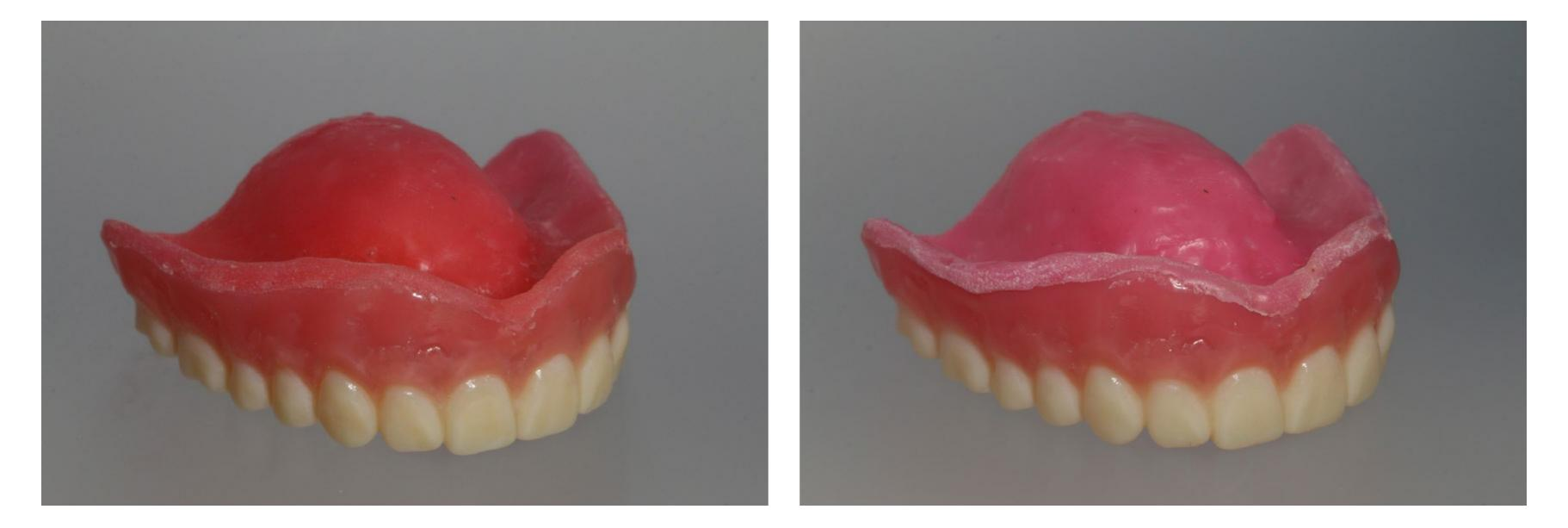

Product used: Elemental Granulate

